

# Small and Large Intestinal pathology, part 2

Manar Hajeer, MD, FRCPath

University of Jordan, School of medicine



# Diseases of the intestines

- ▶ Intestinal obstruction
- ▶ Vascular disorders
- ▶ Malabsorptive diseases and infections
- ▶ **Inflammatory bowel disease.**
- ▶ Polyps and neoplastic diseases



# INFLAMMATORY INTESTINAL DISEASE

- ▶ **Sigmoid Diverticulitis**
- ▶ **Chronic Inflammatory bowel diseases (CIBD)**
  - Crohn disease
  - Ulcerative colitis



# Sigmoid Diverticulitis

- ▶ **Acquired.**
- ▶ Elevated intraluminal pressure in the sigmoid colon
- ▶ Exaggerated peristaltic contractions,
- ▶ Low fiber diet and constipation.
  
- ▶ Pseudodiverticulae
- ▶ Outpouchings of colonic mucosa and submucosa

# MORPHOLOGY

- ▶ Flasklike outpouchings
- ▶ **Mostly in sigmoid colon.**
- ▶ Thin wall (atrophic mucosa, compressed submucosa)
- ▶ Attenuated or absent muscularis.
- ▶ Obstruction leads to diverticulitis.
- ▶ Risk of perforation.
- ▶ Recurrent diverticulitis leads to strictures.

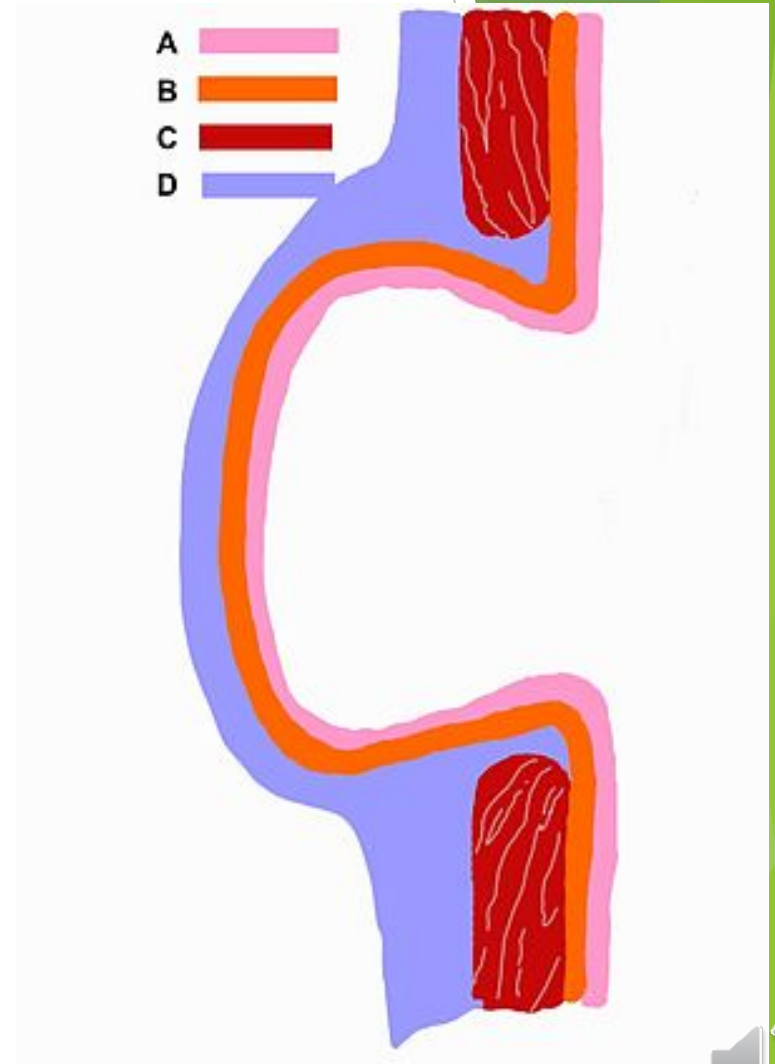

## Diverticulosis



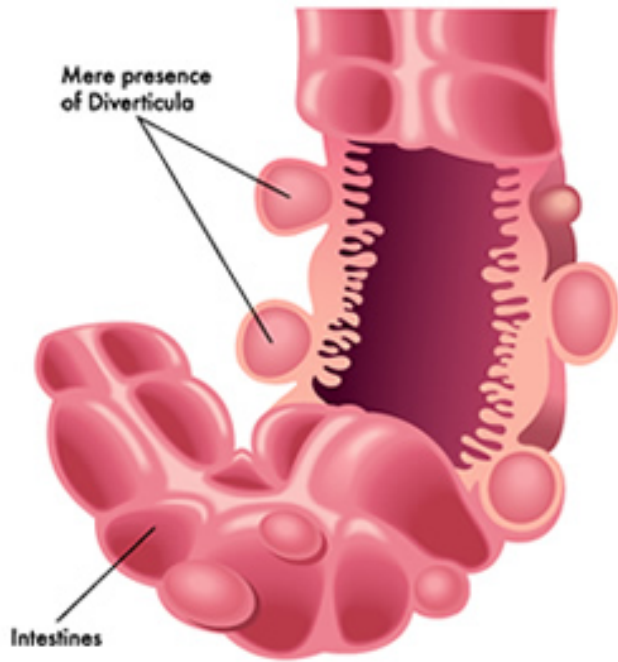

## Diverticulitis









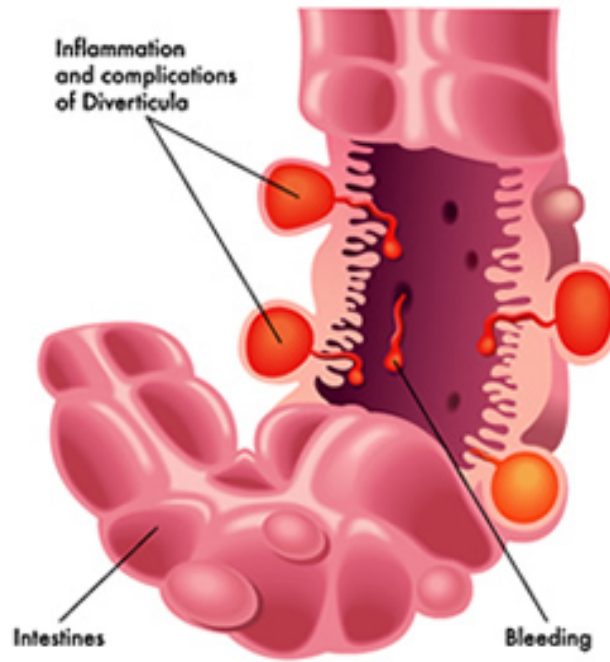

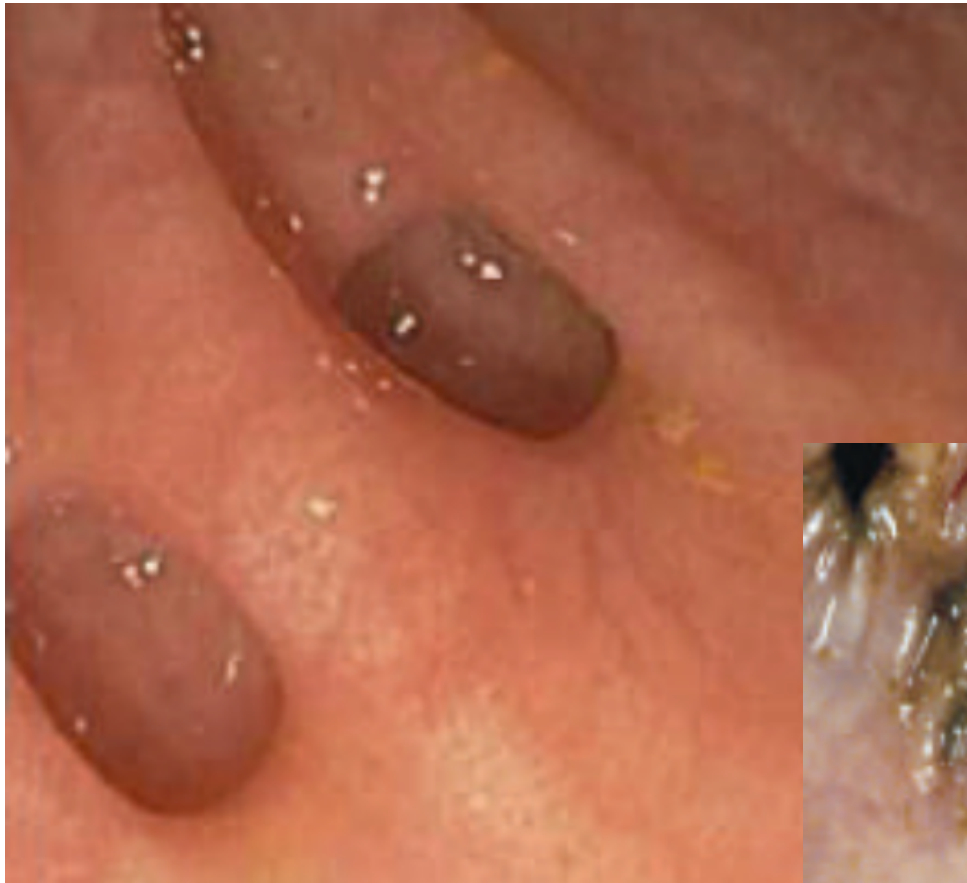

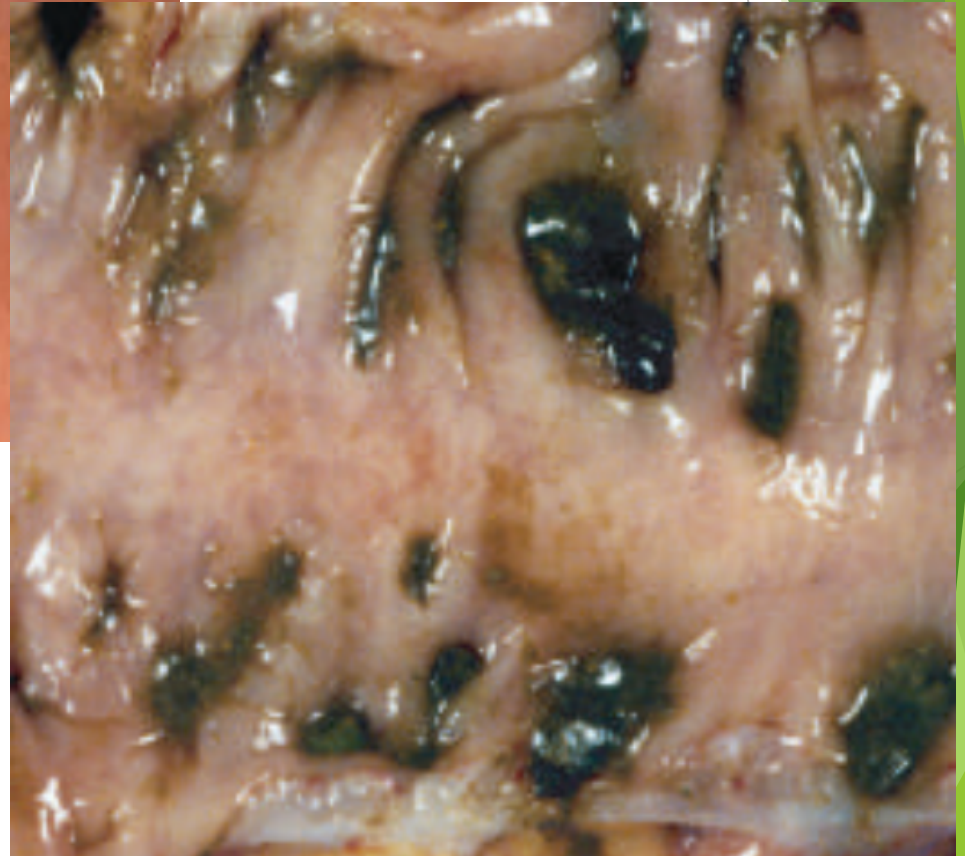

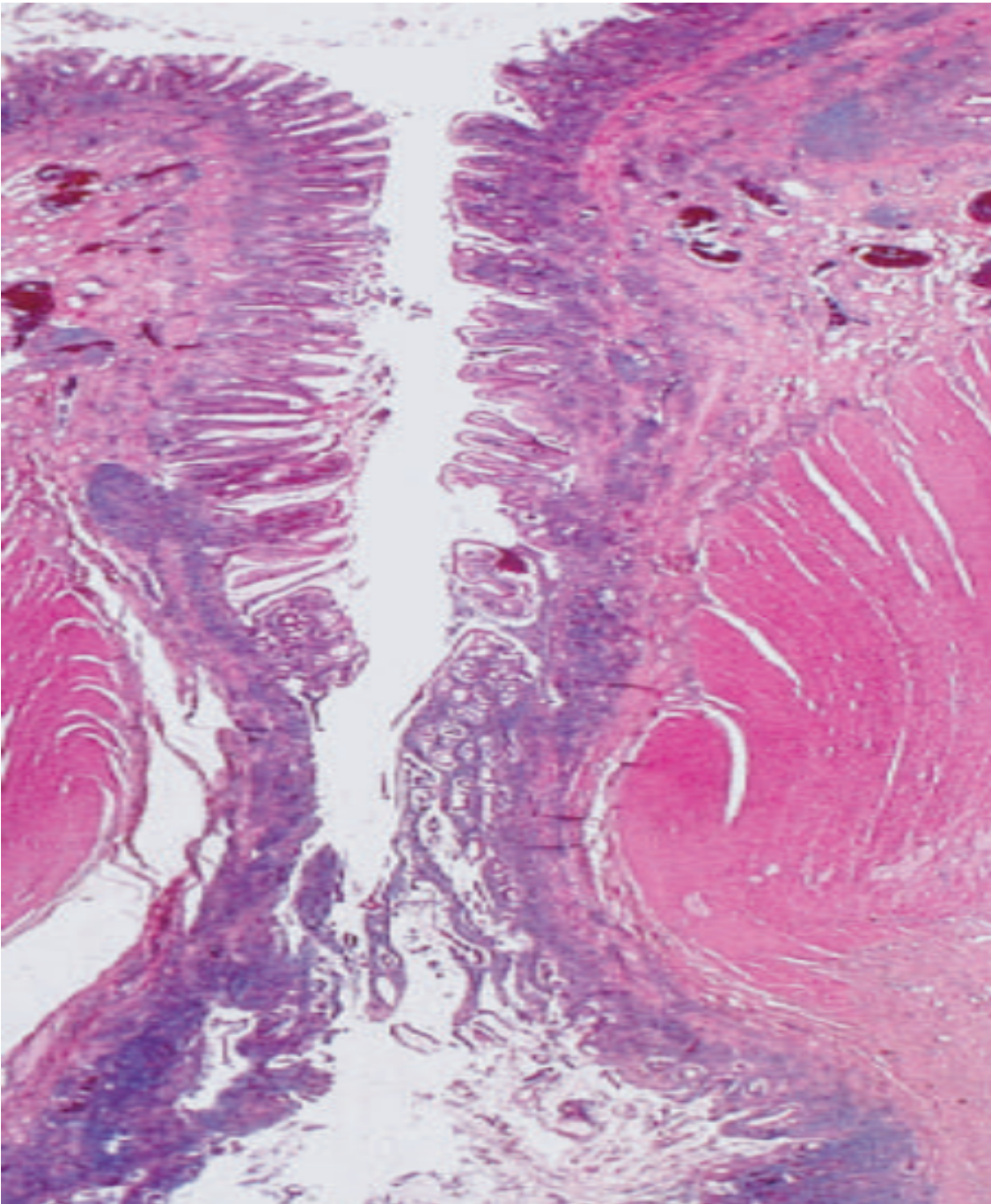

# Clinical Features

- ▶ Mostly asymptomatic.
  - ▶ Intermittent lower abdominal pain
  - ▶ Constipation or diarrhea.
- 
- ▶ Tx
  - ▶ High fiber diet.
  - ▶ Antibiotics in diverticulitis.
  - ▶ Surgery.



# Inflammatory Bowel Disease

- ▶ Chronic IBD.
- ▶ Genetic predisposition.
- ▶ Inappropriate mucosal damage.
  
- ▶ *Ulcerative colitis: limited to the colon and rectum, extends only into mucosa and submucosa.*
  
- ▶ *Crohn disease: regional enteritis, frequent ileal involvement, affect any area in GIT, frequently transmural.*

## CROHN DISEASE

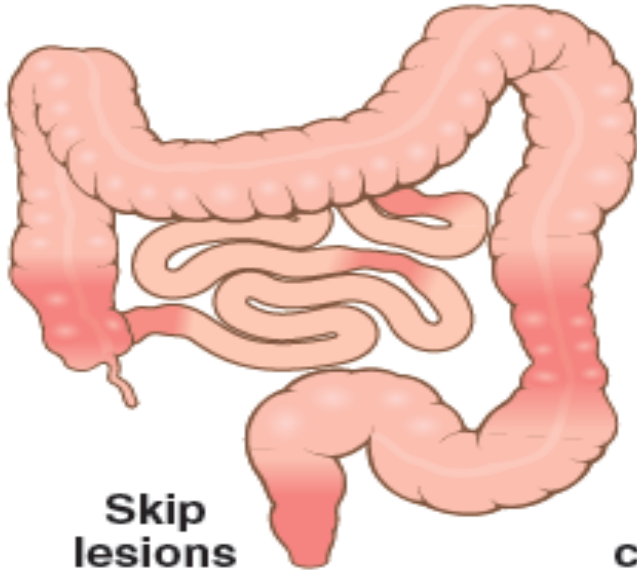

**Skip lesions**

## ULCERATIVE COLITIS



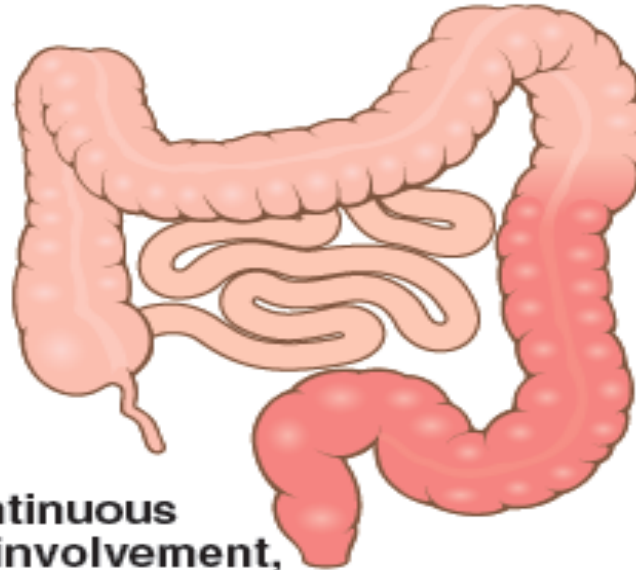

**Continuous colonic involvement, beginning in rectum**



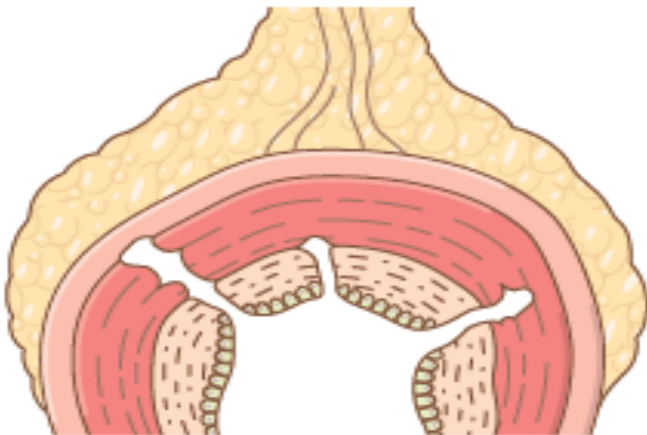

**Transmural inflammation  
Ulcerations  
Fissures**



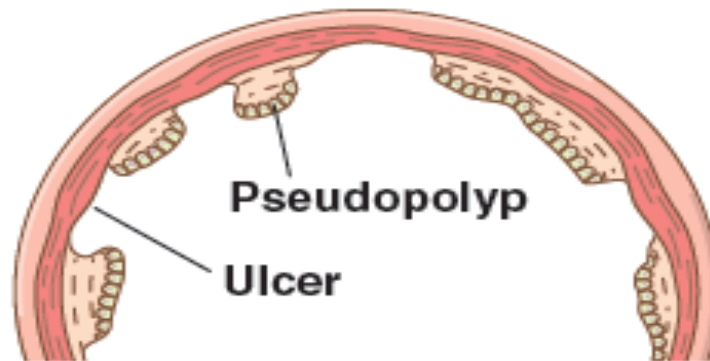

**Pseudopolyp  
Ulcer**



# Epidemiology

- ▶ Adolescence & young adults
- ▶ 2<sup>nd</sup> peak in fifth decade.
- ▶ Geographic variation.
- ▶ **Hygiene hypothesis**: *childhood exposure to environmental microbes prevents excessive immune system reactions. Firm evidence is lacking!!!.*



# Crohn Disease Morphology

- ▶ Macroscopic:
- ▶ Regional enteritis.
- ▶ **Any area of GIT.**
- ▶ Most common sites: terminal ileum, ileocecal valve, and cecum.
- ▶ Small intestine alone 40%
- ▶ Small intestine and colon 30%
- ▶ Colon only 30%
- ▶ **Skip lesions**
- ▶ Strictures common



# Small bowel stricture.



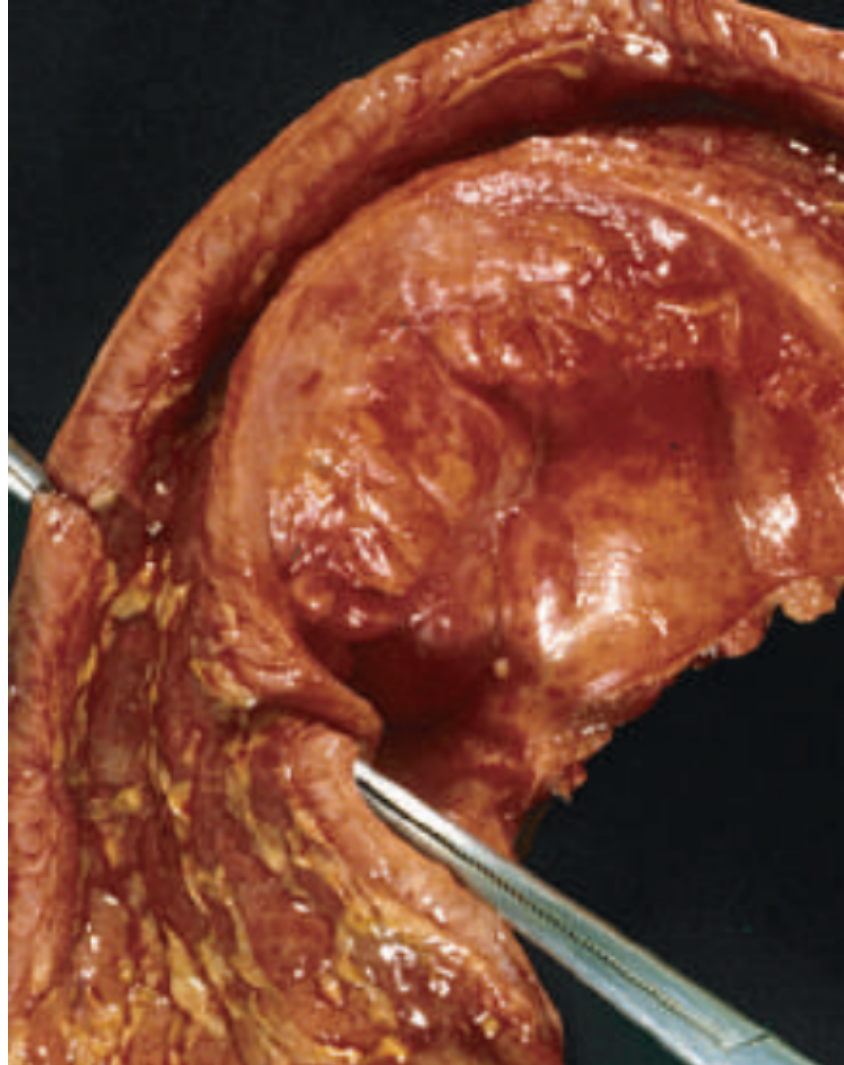

- ▶ Earliest lesion: aphthous ulcer
- ▶ Elongated, serpentine ulcers.
- ▶ Edema , loss of bowel folds.
- ▶ **Cobblestone appearance**
- ▶ **Fissures, fistulas, perforations.**
- ▶ **Thick bowel wall (transmural inflammation, edema, fibrosis, hypertrophic MP)**
- ▶ Creeping fat



Healthy



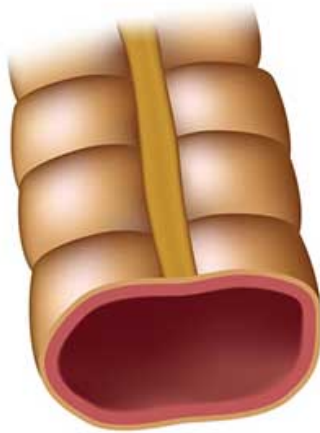

Crohn's disease

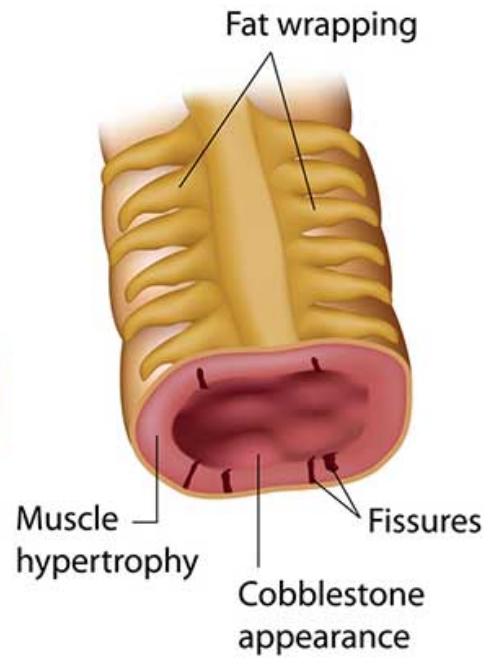

Ulcerative colitis





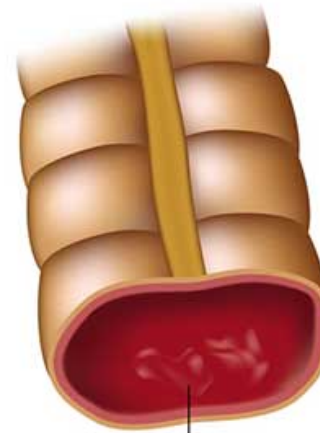

# fissure



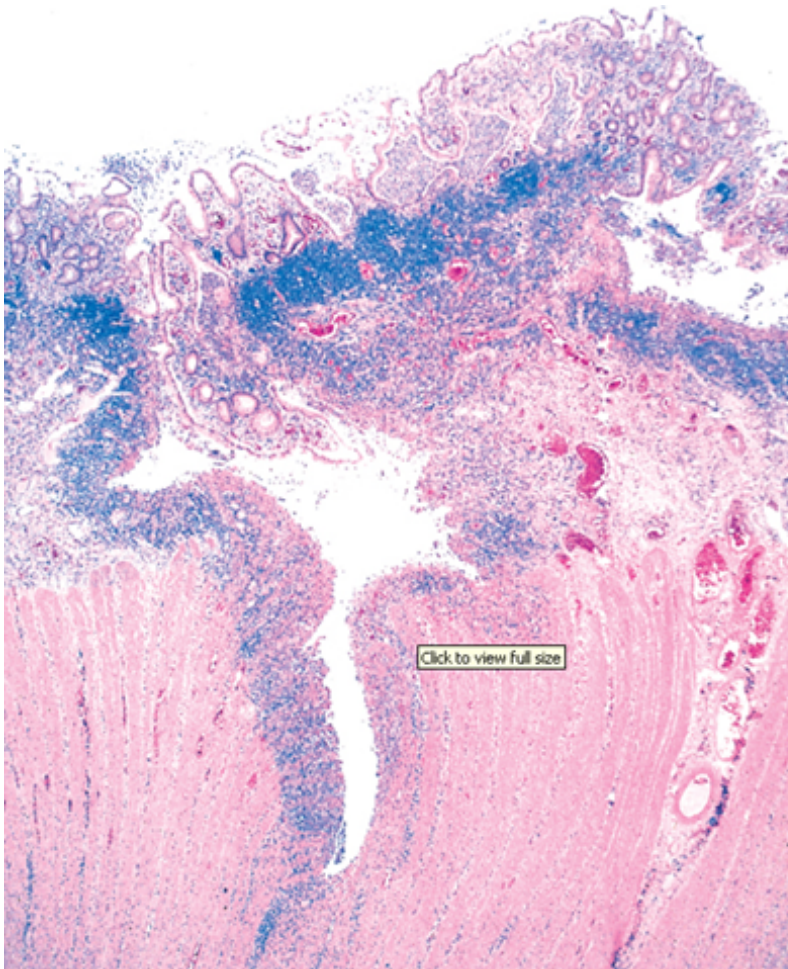

Crohn disease of the colon showing a deep fissure extending into the muscle wall, a second, shallow ulcer (upper right), and relative preservation of the intervening mucosa. Abundant lymphocyte aggregates are present, evident as dense blue patches of cells at the interface between mucosa and submucosa



# Creeping fat



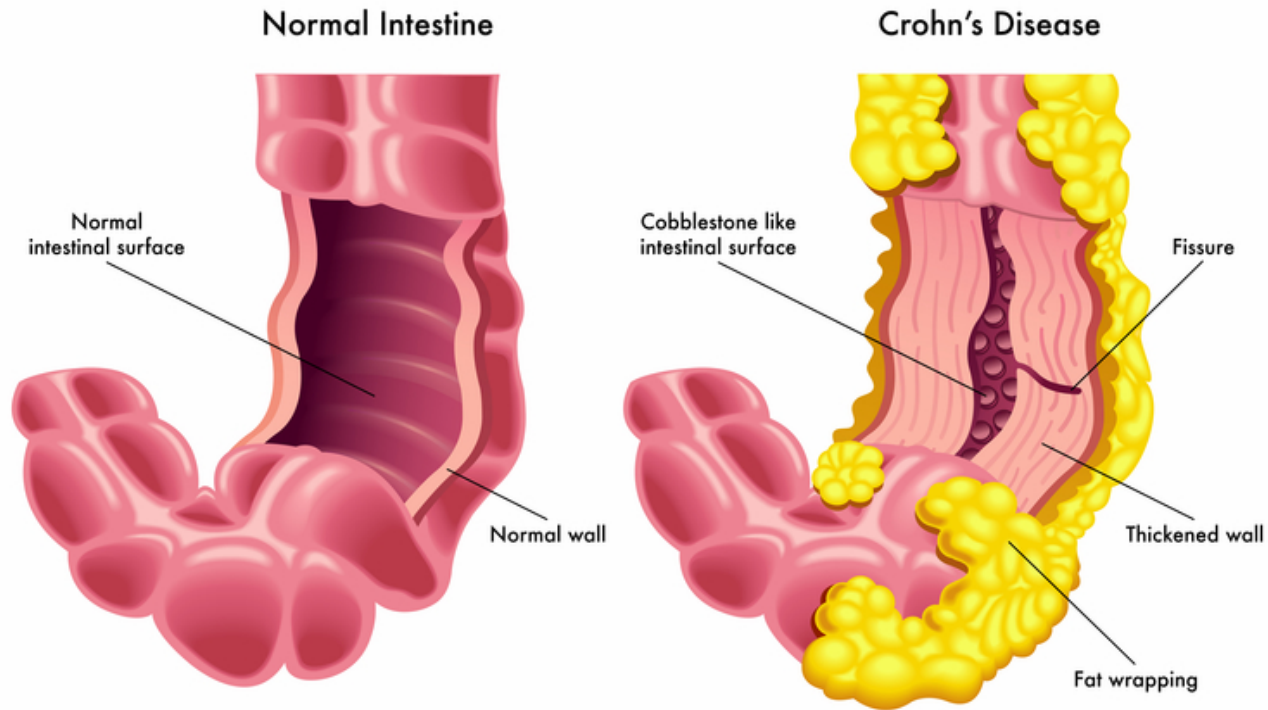

# Cobblestone appearance





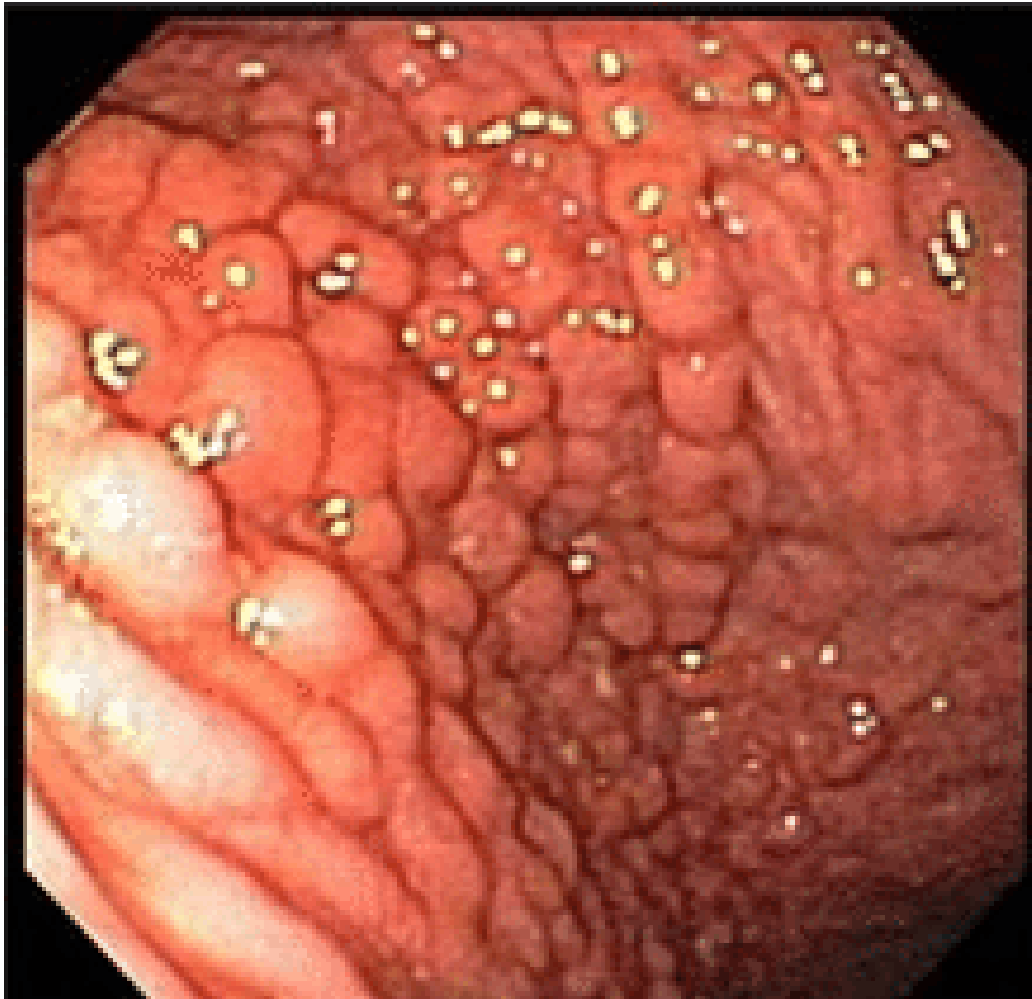

[ResearchGate](#)



- ▶ **Microscopic:**
- ▶ Neutrophils in active disease.
- ▶ Crypt abscesses.
- ▶ Ulceration.
- ▶ Distortion of mucosal architecture
- ▶ Paneth cell metaplasia in left colon
- ▶ Mucosal atrophy.
- ▶ **Noncaseating granulomas (hallmark) only in 35% of cases. Where??????**



# Normal colon

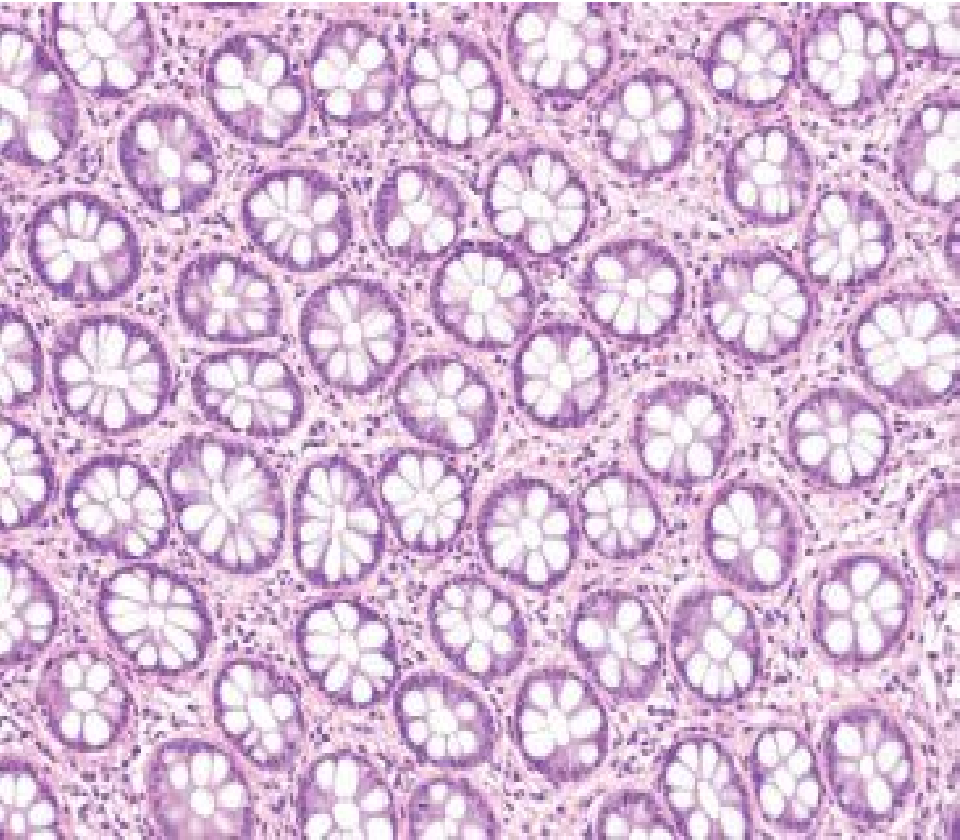

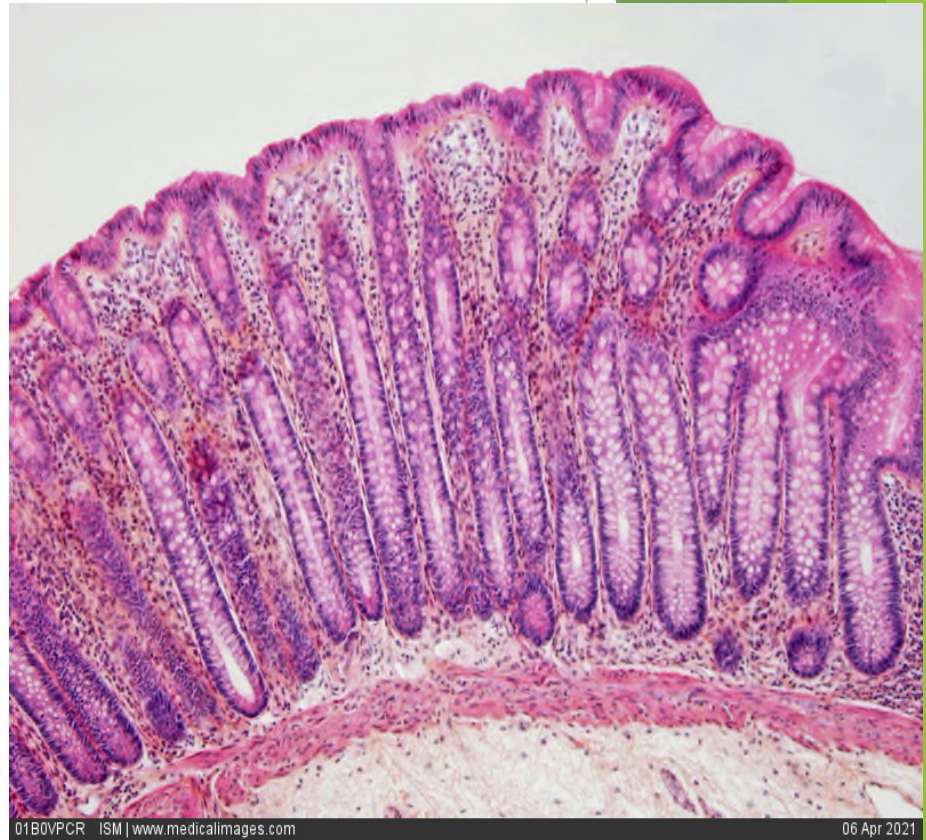

01B0VPCR ISM | www.medicalimages.com

06 Apr 2021



# Haphazardly arranged crypts

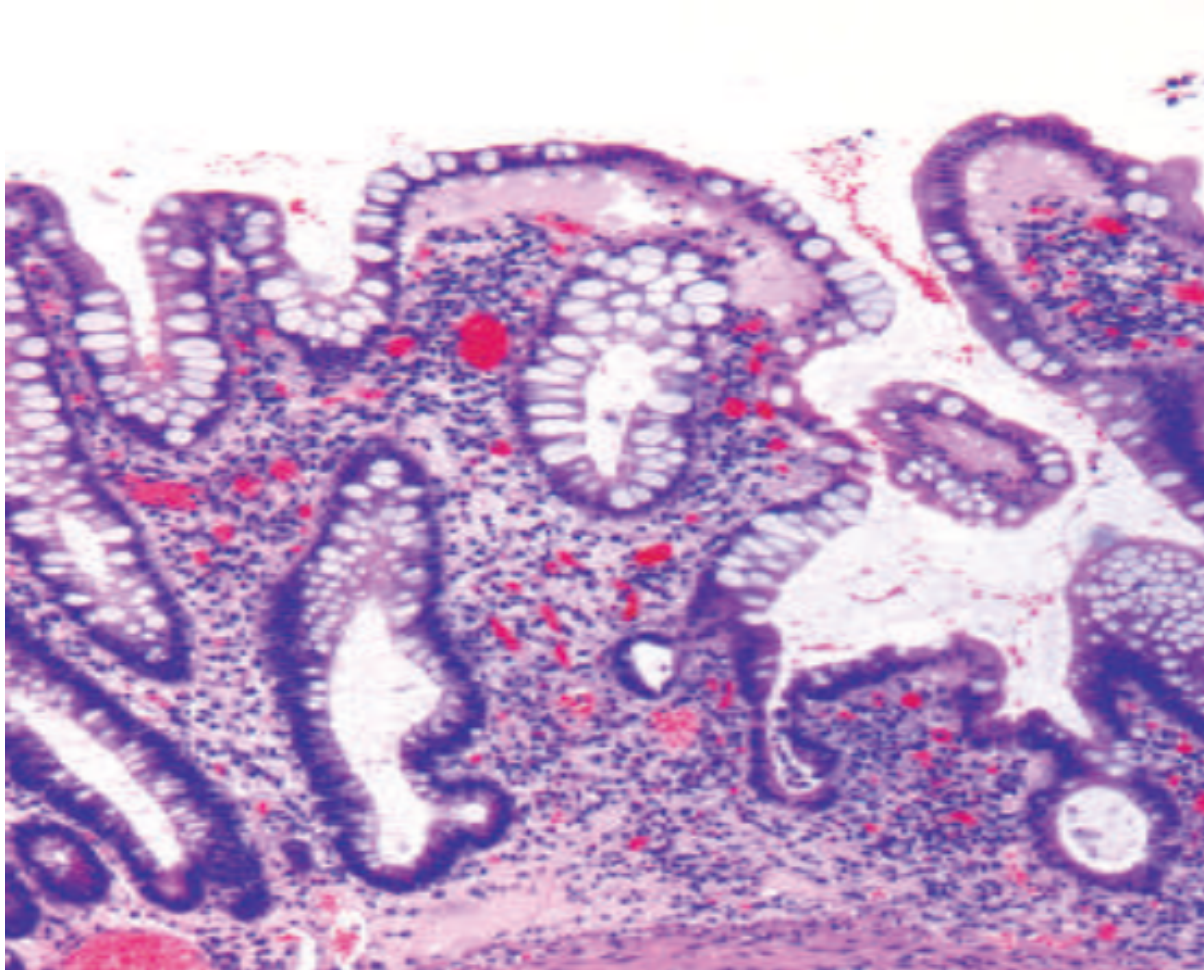

# Transmural inflammation.





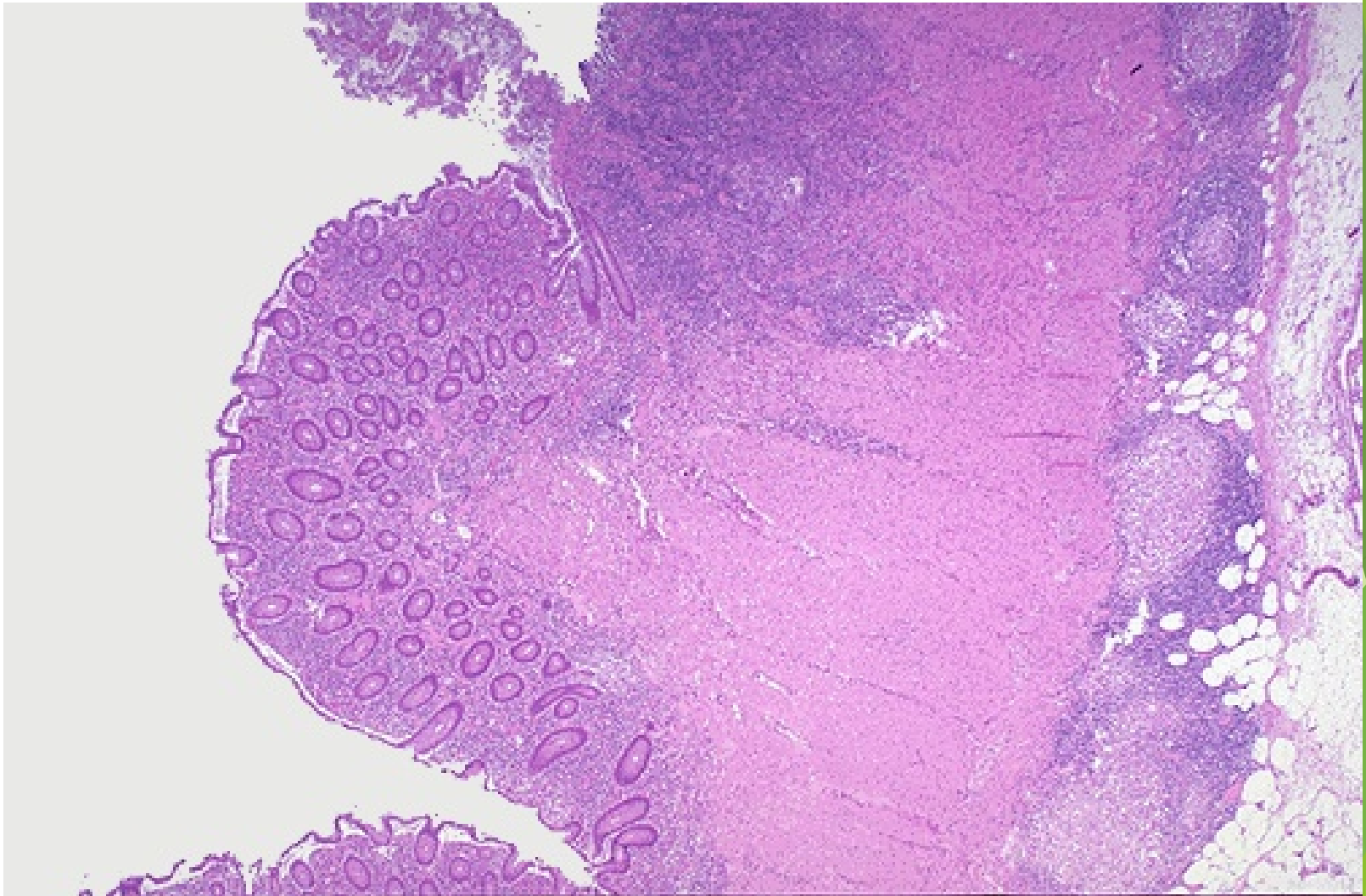

# Non-caseating granuloma.



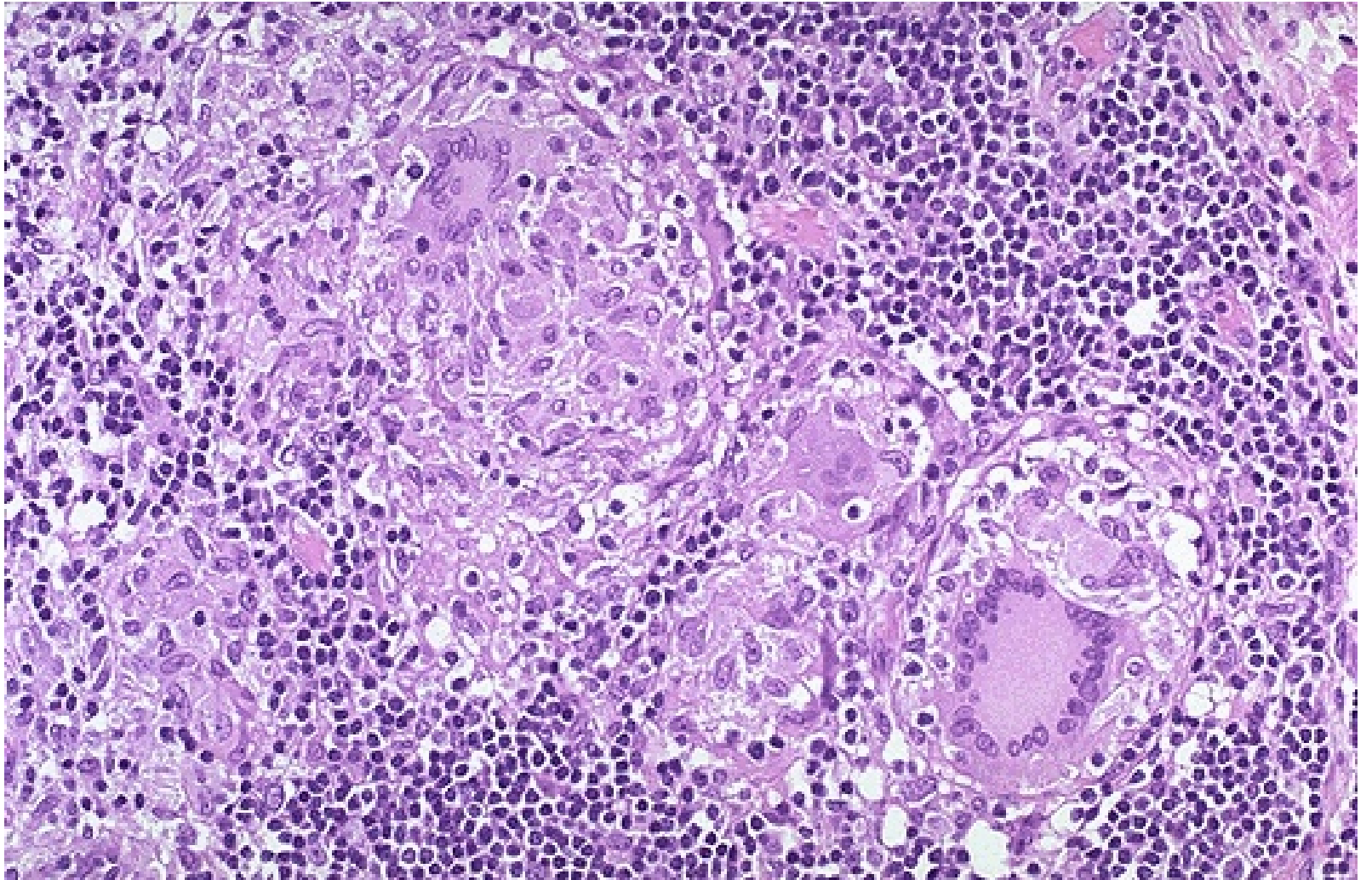

# Clinical Features

- ▶ Intermittent attacks of mild diarrhea, fever, and abdominal pain.
- ▶ Acute right lower-quadrant pain and fever (20%)
- ▶ Bloody diarrhea and abdominal pain (colonic disease)
- ▶ Asymptomatic intervals (weeks to months)
- ▶ Triggers: physical or emotional stress, specific dietary items, NSAID use, and cigarette smoking.





- ▶ Complications:
- ▶ Iron-deficiency anemia
- ▶ Hypoproteinemia and hypoalbuminemia, malabsorption of nutrients, vitamin B12 and bile salts
- ▶ Fistulas, peritoneal abscesses, strictures
- ▶ Risk of colonic adenocarcinoma .....



# *Extra intestinal manifestations*

- ▶ Uveitis
- ▶ Migratory polyarthritits,
- ▶ Sacroiliitis,
- ▶ Ankylosing spondylitis,
- ▶ Erythema nodosum
- ▶ Clubbing of the fingertips
- ▶ **Primary sclerosing cholangitis (more with UC)**





# Erythema nodosum



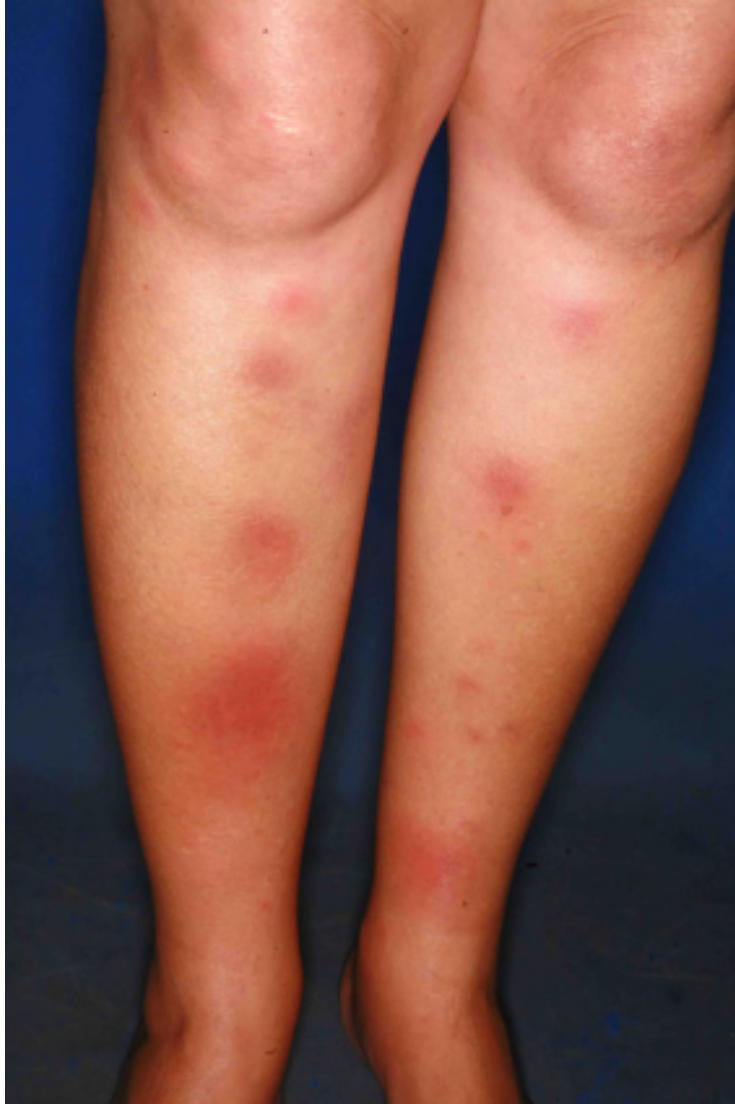

Neurology



# Clubbing



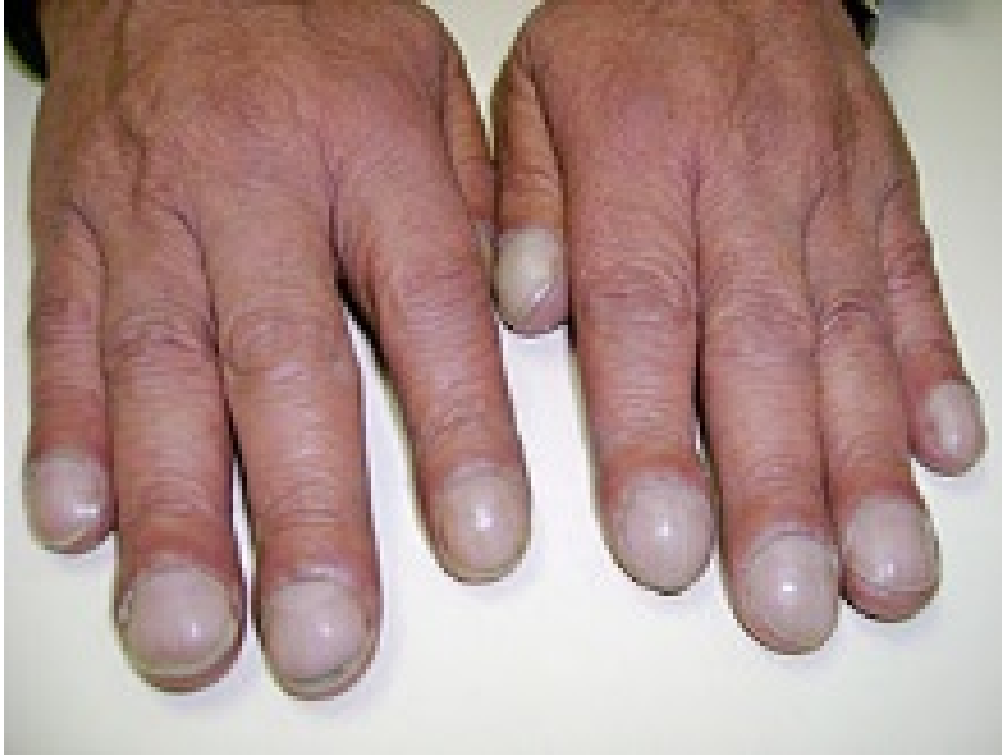

[Wikipedia](#)



# Ulcerative Colitis

## Morphology

- ▶ Always involves the rectum
- ▶ Extends proximally in continuous pattern.
- ▶ Pan colitis.
- ▶ Occasionally focal appendiceal or cecal inflammation.
- ▶ Ulcerative proctitis or ulcerative proctosigmoiditis
- ▶ Small intestine is normal (except in backwash ileitis)



- ▶ **Macroscopic:**
- ▶ Broad-based ulcers.
- ▶ Pseudopolyps
- ▶ Mucosal atrophy in long standing
- ▶ Mural thickening absent
- ▶ Serosal surface normal
- ▶ No strictures
- ▶ Toxic megacolon







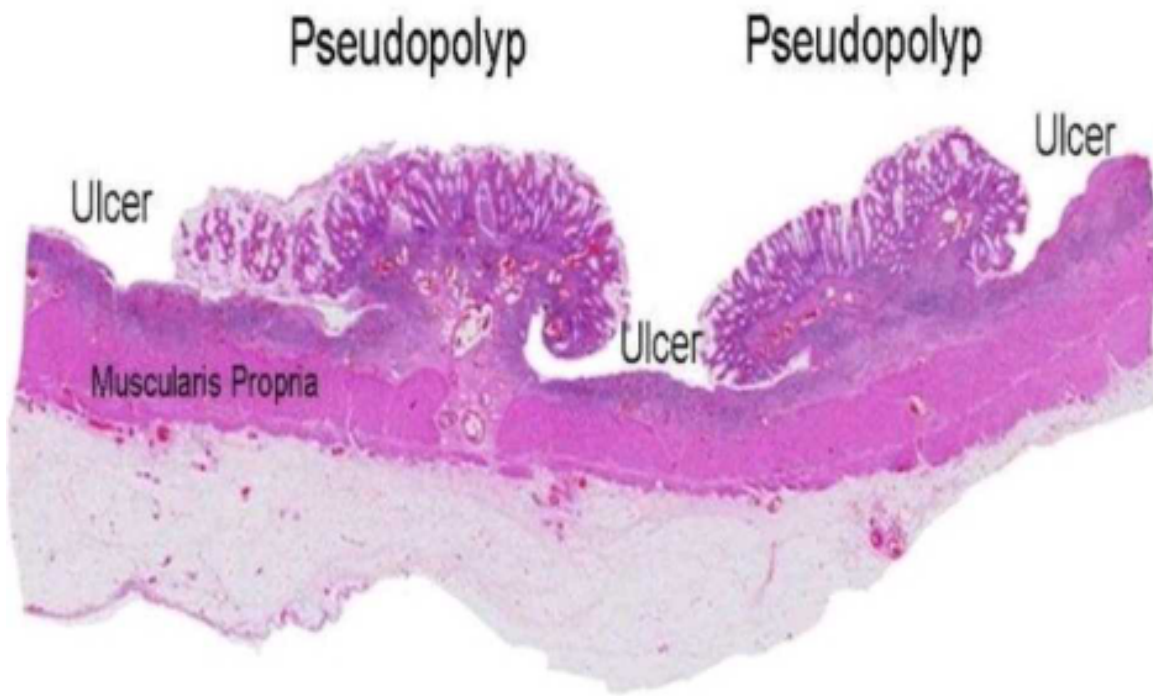

# Toxic megacolon

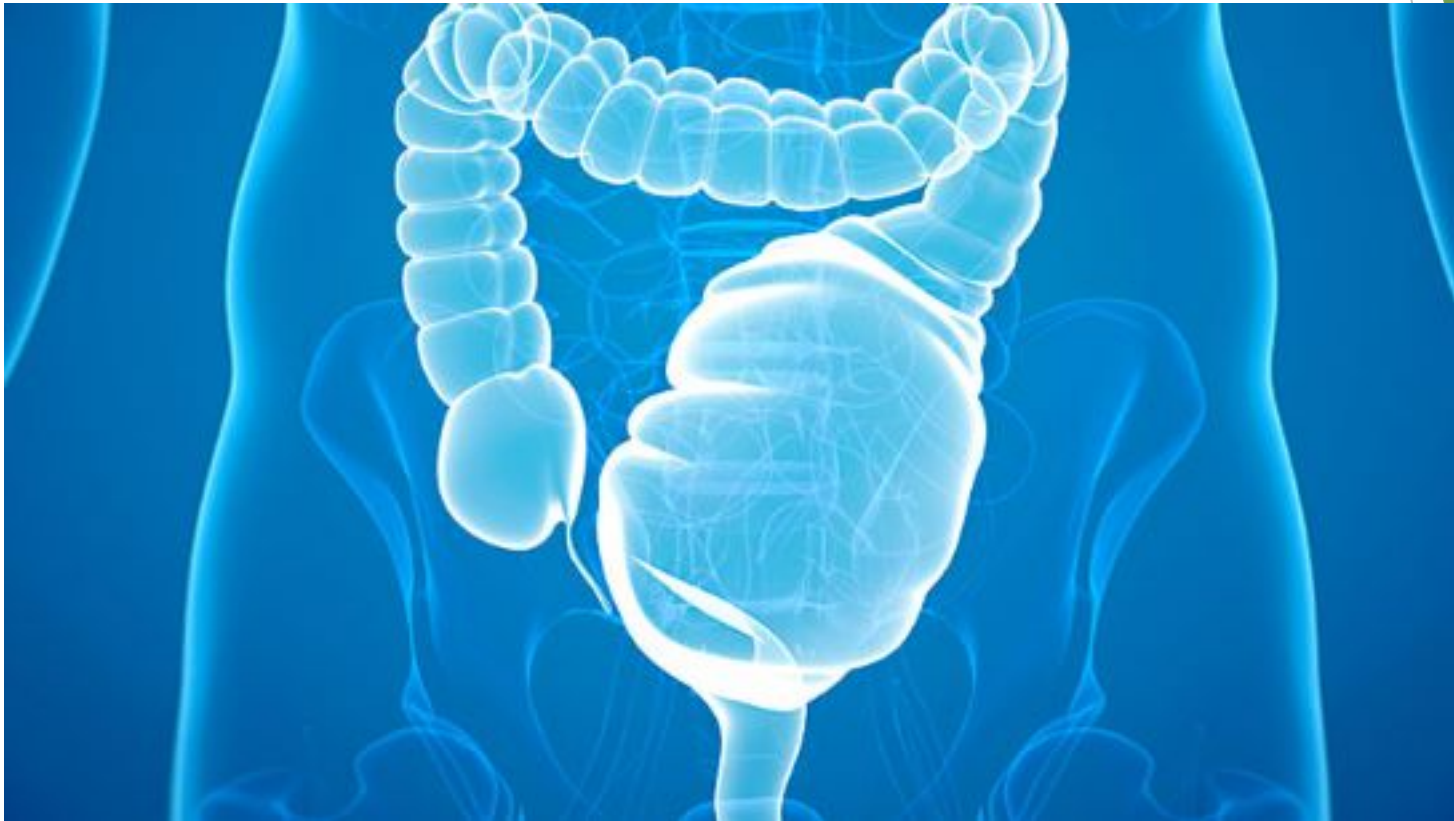

▶ **Microscopic:**

- ▶ Inflammatory infiltrates
- ▶ Crypt abscesses
- ▶ Crypt distortion
- ▶ Epithelial metaplasia
- ▶ Submucosal fibrosis
- ▶ Inflammation limited to mucosa and submucosa.
- ▶ No skip lesions
- ▶ No granulomas.





# Crypt abscesses.



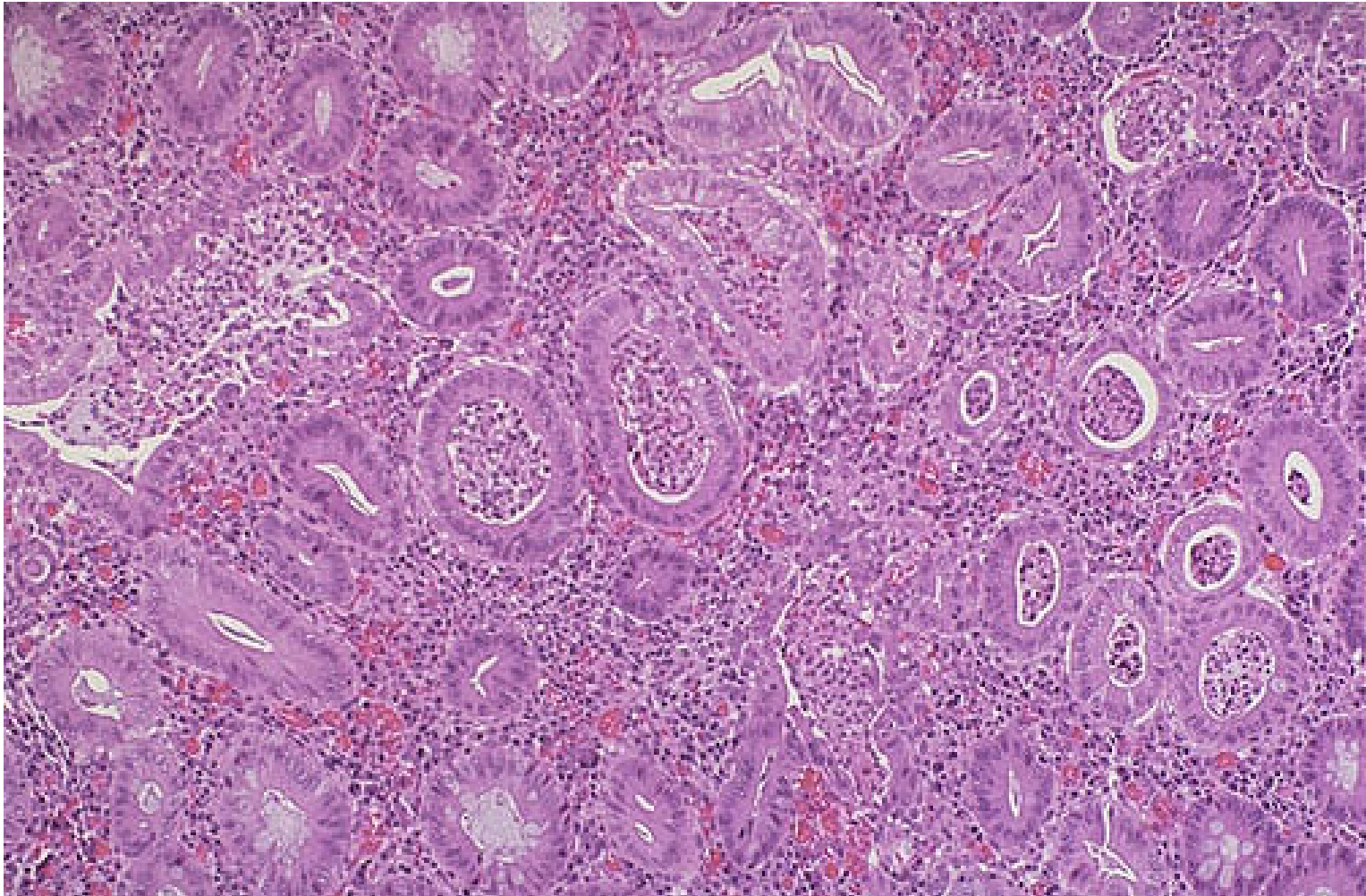

# Mucopurulent material and ulcers.



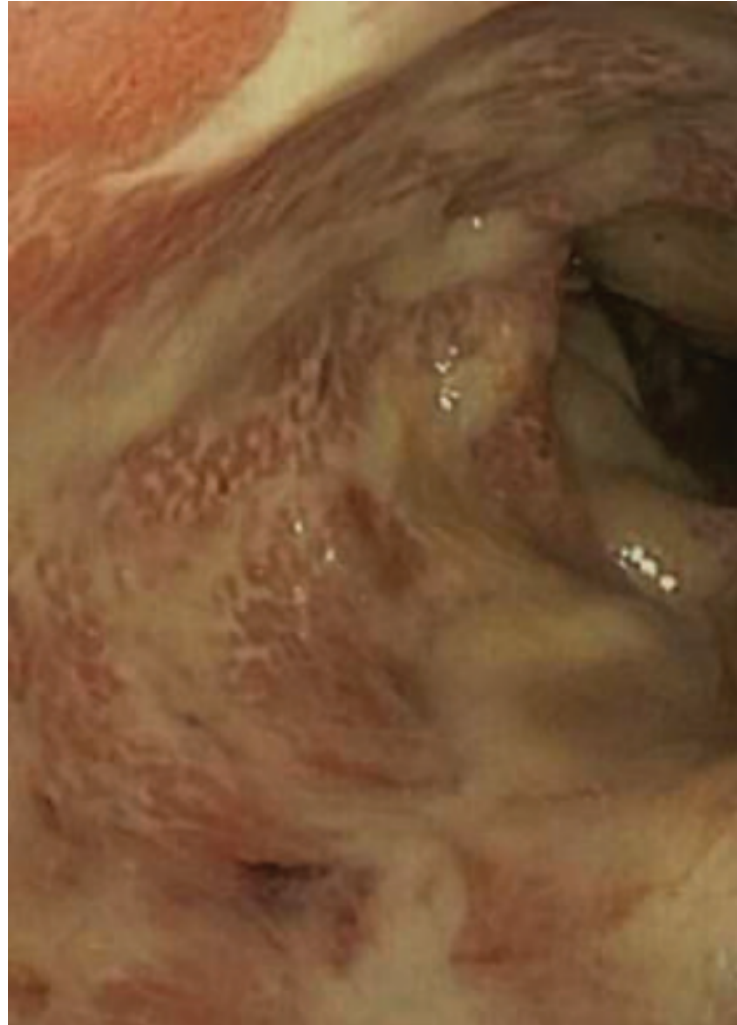

# Pancolitis.



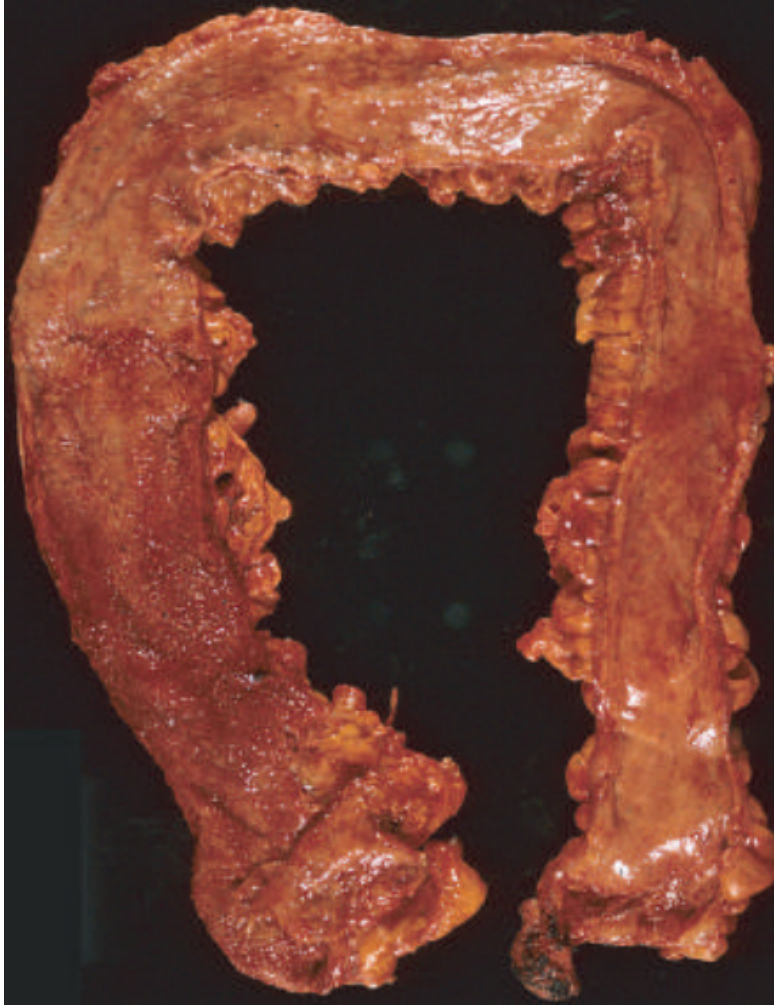



Abrupt transition b/w  
normal and disease segment.



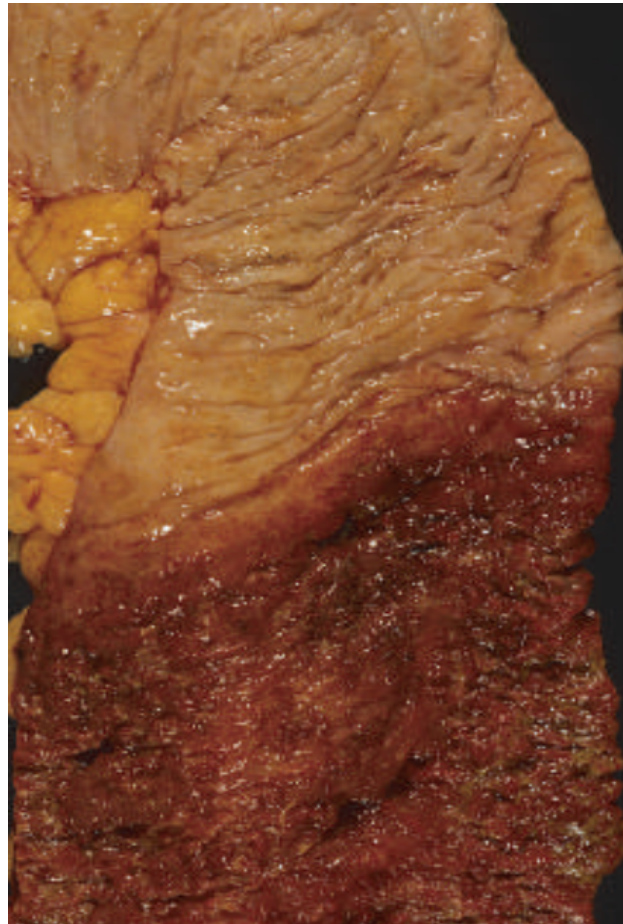



Limited to mucosa





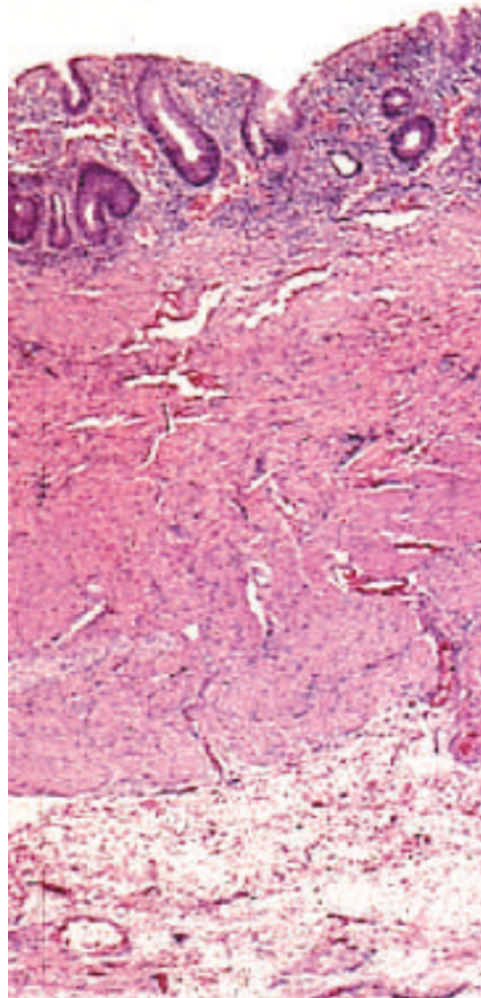

# Clinical Features

- ▶ Relapsing remitting disorder
- ▶ Attacks of bloody mucoid diarrhea +lower abdominal cramps
- ▶ Temporarily relieved by defecation
- ▶ Attacks last for days, weeks, or months.
- ▶ Asymptomatic intervals.
- ▶ Infectious enteritis may trigger disease onset, or cessation of smoking.
  
- ▶ Colectomy cures intestinal disease only



Feature	Crohn Disease	Ulcerative Colitis
<b>Macroscopic</b>		
Bowel region affected	Ileum ± colon	Colon only
Rectal involvement	Sometimes	Always
Distribution	Skip lesions	Diffuse
Stricture	Yes	Rare
Bowel wall appearance	Thick	Thin
Inflammation	Transmural	Limited to mucosa and submucosa
Pseudopolyps	Moderate	Marked
Ulcers	Deep, knifelike	Superficial, broad-based
Lymphoid reaction	Marked	Moderate
Fibrosis	Marked	Mild to none
Serositis	Marked	No
Granulomas	Yes (~35%)	No
Fistulas/sinuses	Yes	No



Feature	Crohn Disease	Ulcerative Colitis
<b>Clinical</b>		
Perianal fistula	Yes (in colonic disease)	No
Fat/vitamin malabsorption	Yes	No
Malignant potential	With colonic involvement	Yes
Recurrence after surgery	Common	No
Toxic megacolon	No	Yes

NOTE: Not all features may be present in a single case.



# Colitis-Associated Neoplasia

- ▶ Long standing UC and CD.
- ▶ Begins as dysplasia >>>> carcinoma.
- ▶ **Risk depends on**
- ▶ **Duration of disease:** increase after 8-10 years .
- ▶ **Extent of involvement:** more with pancolitis.
- ▶ **Inflammation:** frequency & severity of active disease with neutrophils.

