THE RESPIRATORY SYSTEM

MARAM ABDALJALEEL, MD DERMATOPATHOLOGIST AND NEUROPATHOLOGIST



https://www.123rf.com/photo_38644498_stock-illustration-mascot-illustration-of-the-lungs-coughing-violently.html

OBJECTIVES:

- Function and anatomy
- Atelectasis (Collapse)
- Acute respiratory distress syndrome (ARDS)
- Restrictive vs. Obstructive lung diseases



FUNCTION AND ANATOMY:

The major function of the lung is to replenish oxygen and remove carbon dioxide from blood.



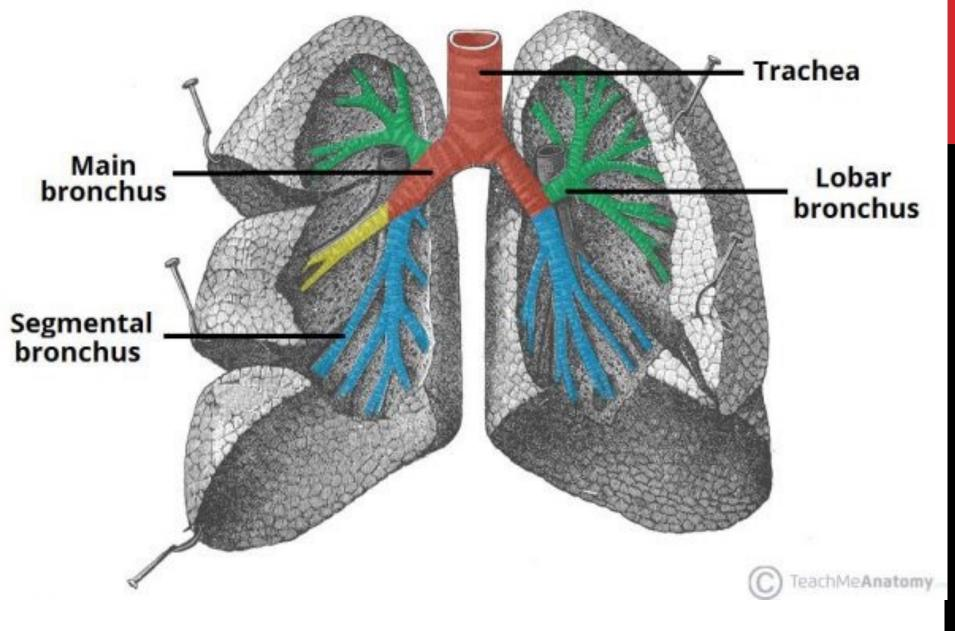



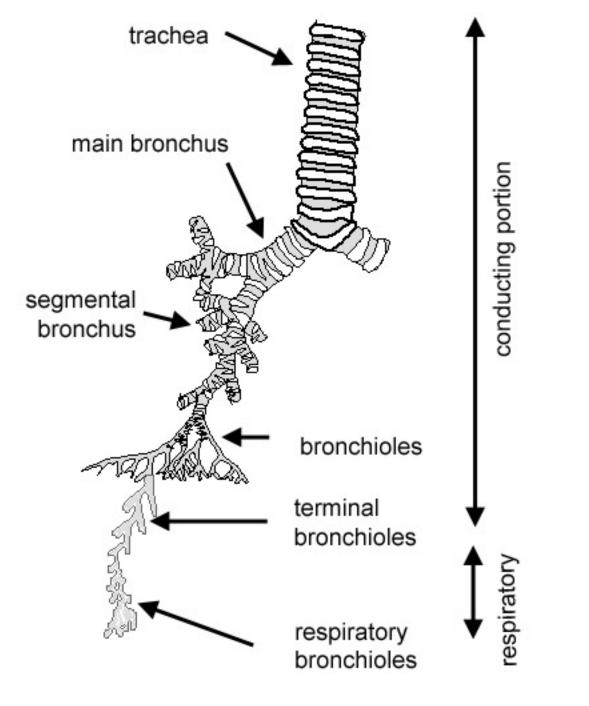



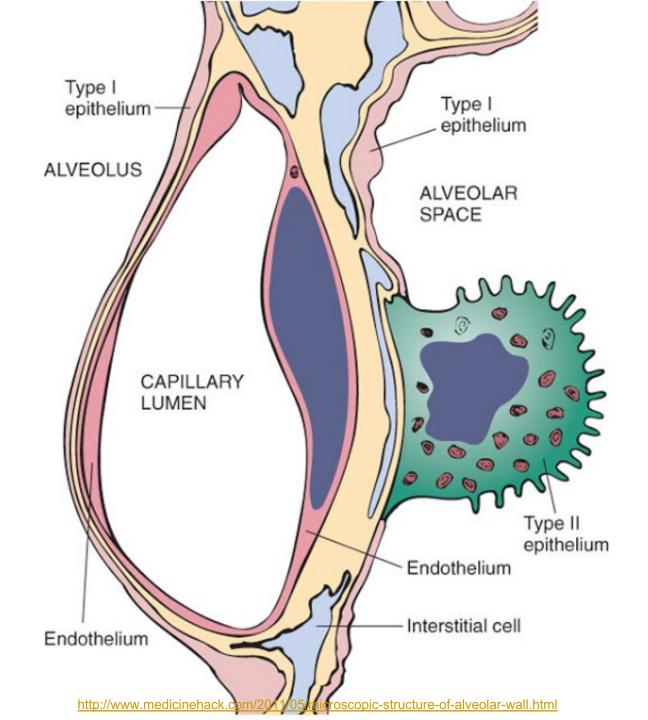



ATELECTASIS (COLLAPSE)

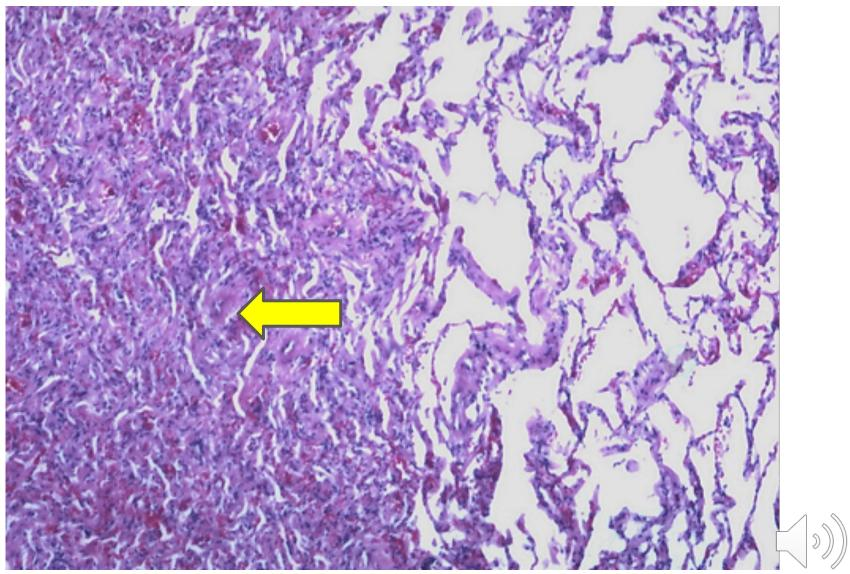

https://teachmesurgery.com/perioperative/cardiorespiratory/atelectasis/

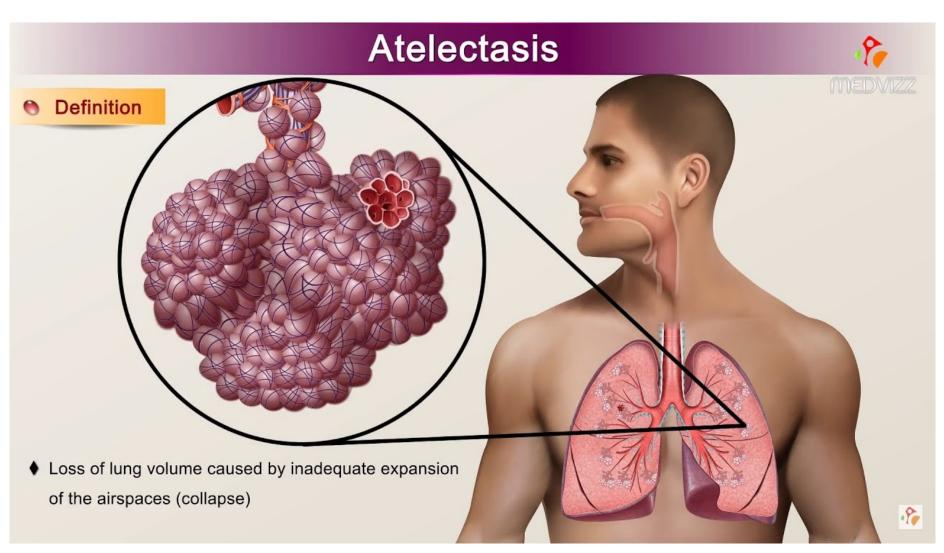



ATELECTASIS (COLLAPSE)

- is loss of lung volume caused by <u>inadequate expansion of air</u> <u>spaces.</u>
- It results in shunting of inadequately oxygenated blood from pulmonary arteries into veins, thus giving rise to a ventilation perfusion imbalance and hypoxia.

THREE TYPES:

- Resorption atelectasis
- Compression atelectasis
- Contraction atelectasis (cicatrization atelectasis)



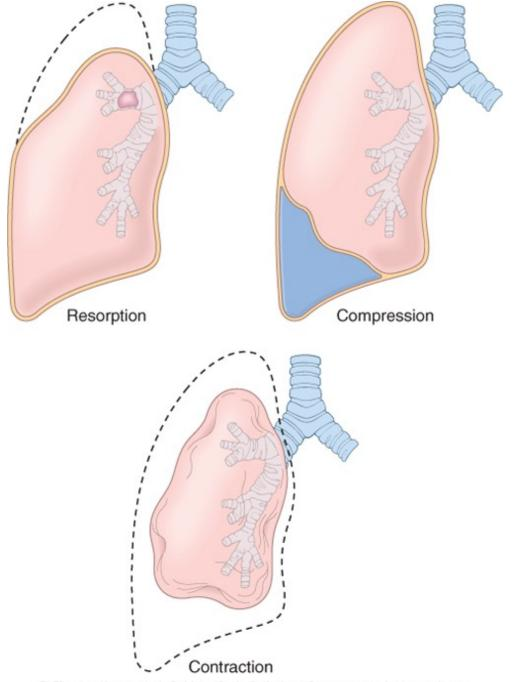



© Elsevier. Kumar et al: Robbins Basic Pathology 8e - www.studentconsult.com

1.RESORPTION ATELECTASIS

- Due to total obstruction of a bronchus preventing air from reaching distal airways.
- The air already present gradually becomes absorbed, and alveolar collapse follows.
- Airway obstruction occurs in bronchi, segmental bronchi or terminal bronchi.



RESORPTION ATELECTASIS, CAUSED BY:

- The most common cause is <u>Obstruction of a bronchus by</u>:
 - Intrabronchial mucous or mucopurelant plugs in post operative patients.
 - ✓ Foreign body aspiration, especially in children
 - Obstructive lung disease: bronchial asthma, bronchiectasis, chronic bronchitis
 - Intrabronchial tumors.



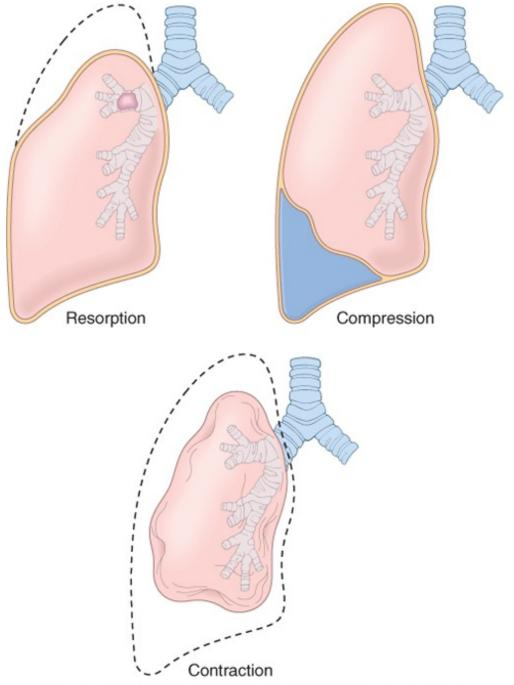



© Elsevier. Kumar et al: Robbins Basic Pathology 8e - www.studentconsult.com

2. COMPRESSION ATELECTASIS

 caused by accumulation of fluid, blood, or air within pleural cavity, which mechanically collapse adjacent lung (small airways and alveoli)

- a. Pleural effusion like in Congestive Heart Failure
- b. Pneumothorax: air in the pleural cavity
- → Both can increase the pressure and compress the adjacent lung

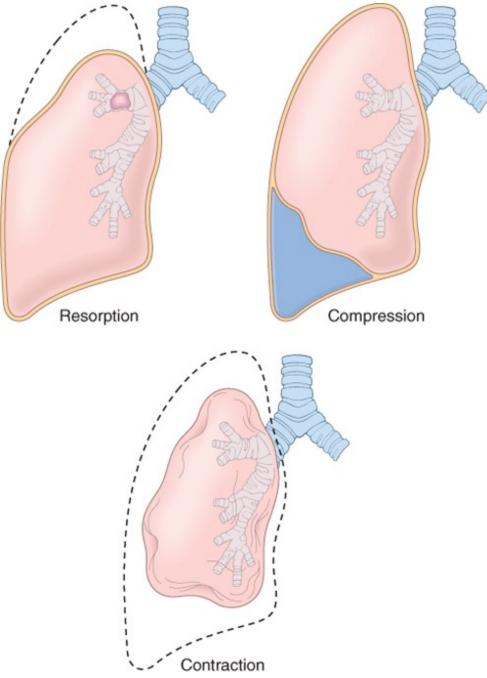



© Elsevier. Kumar et al: Robbins Basic Pathology 8e - www.studentconsult.com

3. CONTRACTION ATELECTASIS (CICATRIZATION ATELECTASIS)

• Occurs due to local or generalized fibrosis of the lung or pleura that prevents full expansion of the lung.

Atelectasis (except when caused by contraction) is potentially reversible and should be treated promptly to prevent hypoxemia and superimposed infection of the collapsed lung.



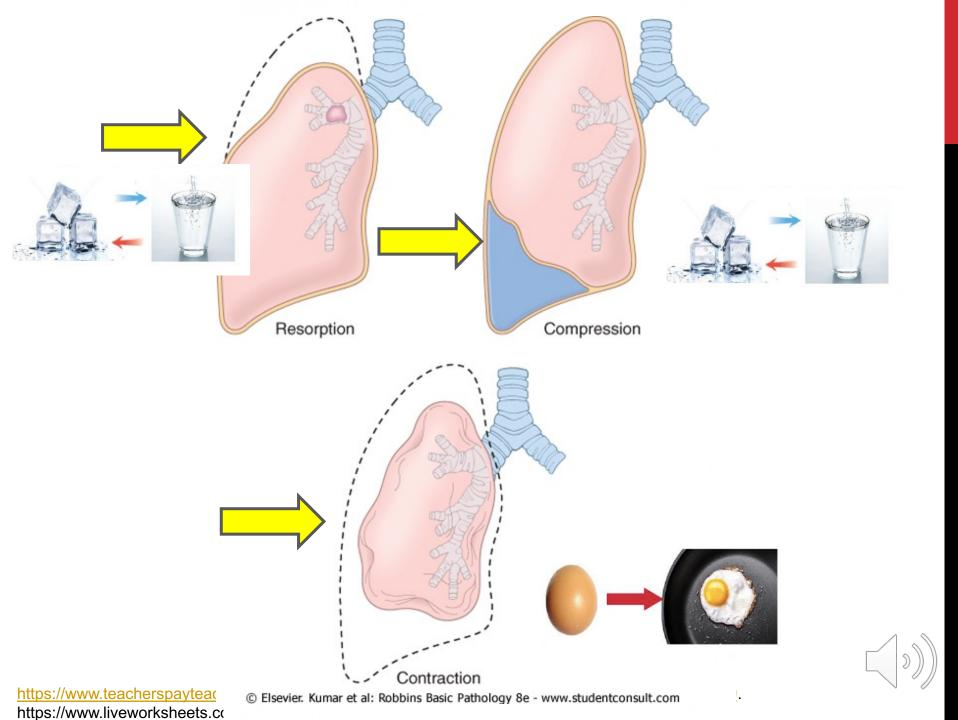

ACUTE RESPIRATORY DISTRESS SYNDROME (ARDS)

• The epidemiology and definition are evolving.

• Formerly considered to be the severe end of a spectrum of acute lung injury

 Defined as respiratory failure occurring within 1 week of a known clinical insult with bilateral opacities on chest imaging, NOT fully explained by effusions, atelectasis, cardiac failure, or fluid overload.

ACUTE RESPIRATORY DISTRESS SYNDROME (ARDS):

- graded based on the severity of the changes in arterial blood oxygenation.
- Causes are diverse

 extensive bilateral injury to alveoli known histologically as <u>diffuse alveolar damage (DAD)</u>



ARDS; TRIGGERS:

- ➢ pneumonia (35%–45%)
- ➤ sepsis (30%-35)
- > Aspiration
- trauma (including brain injury, abdominal surgery, and multiple fractures)
- > pancreatitis
- transfusion reactions.



SEVERE ARDS:

- characterized by rapid onset of life-threatening:
 - a. respiratory insufficiency.
 - b. Cyanosis
 - c. **Severe arterial hypoxemia** that becomes refractory to oxygen therapy and may progress to multisystem organ failure.



ARDS should not be confused with respiratory distress syndrome of the newborn; the latter is caused by a deficiency of surfactant caused by prematurity.

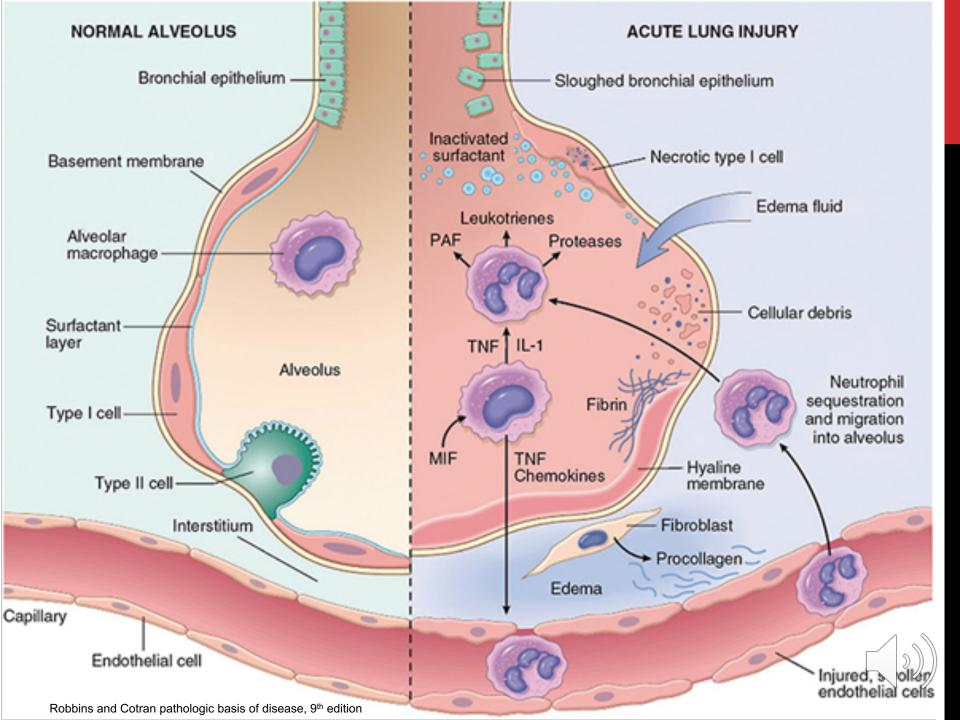

PATHOGENESIS:

• the integrity of the alveolar-capillary membrane is compromised by endothelial and epithelial injury.

 As early as 30 minutes after an acute insult, there is increased synthesis and release of IL-8, IL-1 and TNF by pulmonary macrophages.

- leading to endothelial activation and sequestration
- activation & chemotaxis of neutrophils in pulmonary capillaries.



PATHOGENESIS/CONT.

 Activated neutrophils release reactive oxygen species & proteases that damage the alveolar epithelium and endothelium causing vascular leakiness and loss of surfactant that render the alveolar unit unable to expand.

• the destructive forces are counteracted by endogenous antiproteases and anti-oxidants



 In the end, it is the balance between the destructive and protective factors that determines the degree of tissue injury and clinical severity of the ARDS.



HISTOLOGY:

• In the acute phase of ARDS :

- The most characteristic finding is the presence of hyaline membranes
- consists of fibrin-rich edema fluid admixed with remnants of necrotic epithelial cells (similar to respiratory distress syndrome of the newborn)



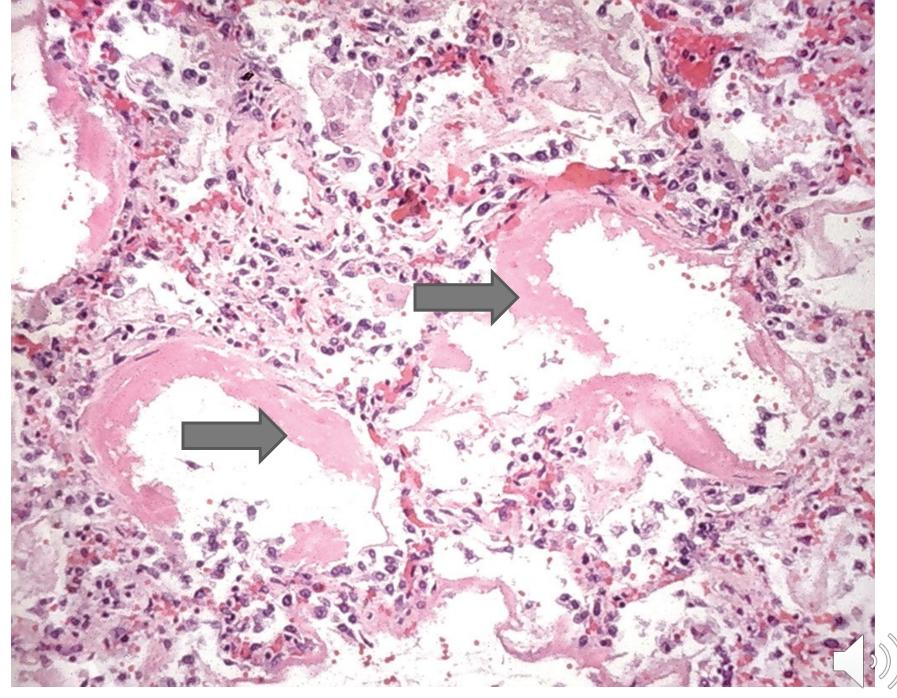

HISTOLOGY:

In the organizing stage:

> proliferation of type II pneumocytes

intraalveolar fibrosis due to organization of the fibrin-rich exudates.

Marked thickening of the alveolar septa due to proliferation of interstitial cells and collagen deposition.

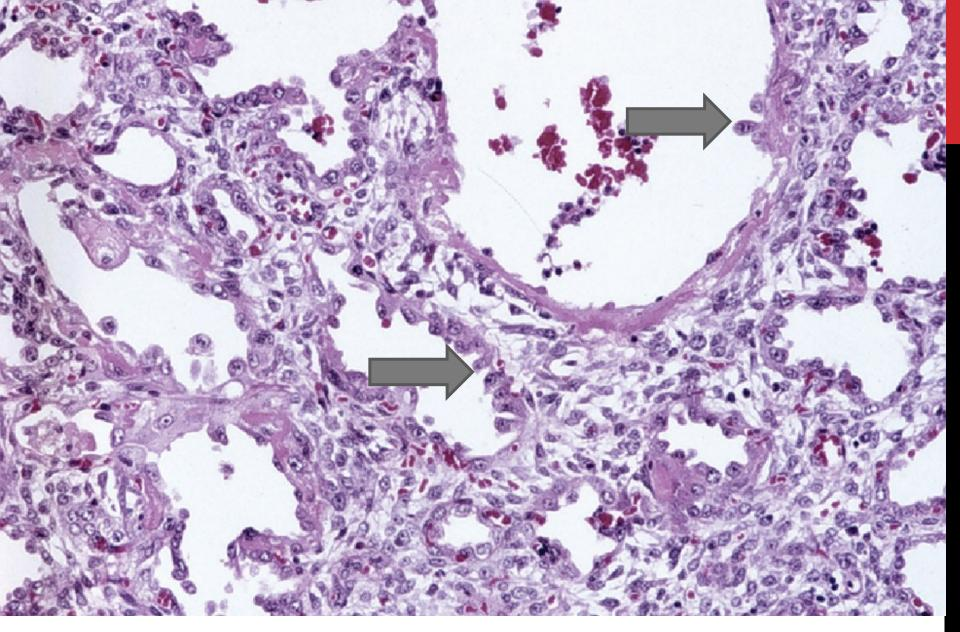



FIGURE 13.3B, ROBBINS BASIC PATHOLOGY, 10TH EDITION

CLINICAL FEATURES

• Patients are hospitalized for one of the predisposing conditions

 Profound <u>dyspnea</u> and tachypnea followed by increasing <u>cyanosis</u> and <u>hypoxemia</u>, <u>respiratory failure</u>, and the appearance of diffuse bilateral infiltrates on radiographic examination.

Hypoxemia may be refractory to oxygen therapy



OUTCOME:

• The overall hospital mortality rate is 38.5%.

 Most patients who survive the acute insult recover normal respiratory function within 6 to 12 months, but the rest develop diffuse interstitial fibrosis leading to chronic respiratory insufficiency



PREDICTORS OF POOR PROGNOSIS

- 1. advanced age
- 2. bacteremia (sepsis)
- 3. development of multiorgan failure



COVID-19 & ARDS

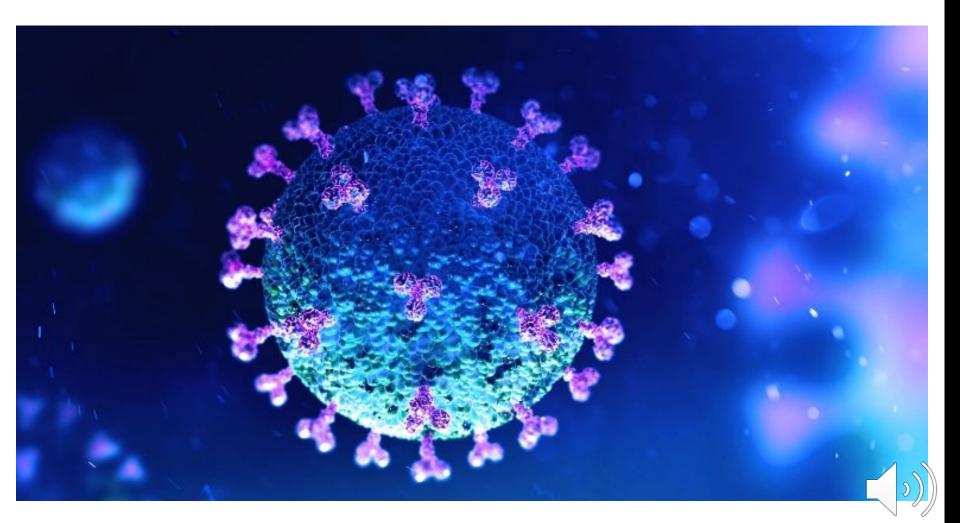

• COVID-19 pandemic!

• Variable presentations

• COVID-19-associated ARDS! Is it different?

• Some studies, 1/3 had severe ARDS



Pathogenesis of COVID-19-induced ARDS: implications for an aging population COVID-19-associated acute respiratory distress syndrome: is a different approach to management warranted?

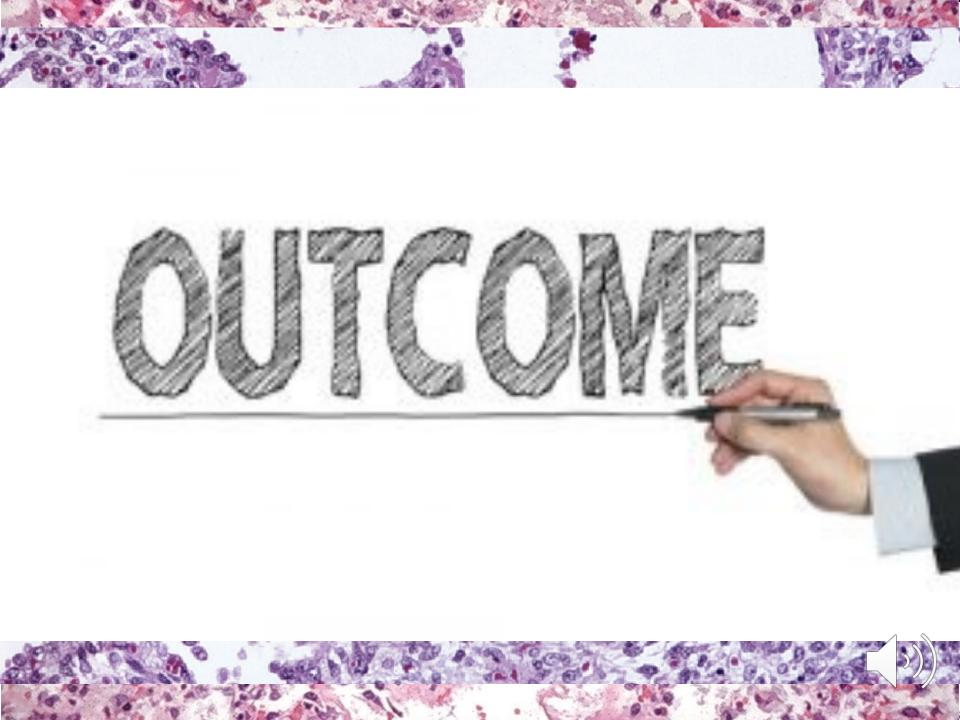

OBSTRUCTIVE VS. RESTRICTIVE

DIFFUSE PULMONARY DISEASES can be classified into two Categories:

1- **OBSTRUCTIVE AIRWAY DISEASES:** characterized by an increase in resistance to airflow caused by partial or complete obstruction at any level

2- **RESTRICTIVE DISEASES**: characterized by reduced expansion of lung parenchyma and decreased total lung capacity.

Restrictive defects occur in two general conditions:

- 1. chest wall disorders in the presence of normal lungs:
 - severe obesity, diseases of the pleura, and neuromuscular disorders that affect the respiratory muscles
- 2. acute or chronic interstitial lung diseases:
 - > The classic **acute** restrictive disease is **ARDS**.
 - Chronic restrictive diseases include the pneumoconioses, interstitial fibrosis of unknown etiology, and sarcoidosis.



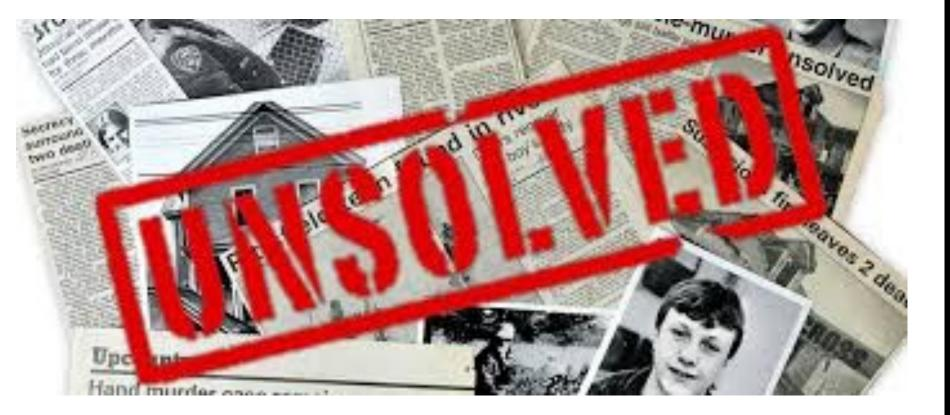



A 58-year-old man with ischemic heart disease undergoes coronary artery bypass graft surgery under general anesthesia. Two days postoperatively, he experiences increasing respiratory difficulty with decreasing arterial oxygen saturation. On physical examination, his heart rate is regular at 78/min, respirations are 25/min, and blood pressure is 135/85 mmHg. The hemoglobin concentration has remained unchanged, at 13.7 g/dL, since surgery. After he coughs up a large amount of mucoid sputum, his condition improves. Which of the following types of atelectasis does he most likely have?

A) Compression

B) Contraction

C) Resorption



A 58 year old man with ischamic heart disease

undergoes coronary artery bypass graft surgery under general anesthesia. Two days postoperatively, he

experiments increasing respiratory difficulty with decreasing arterial oxygen saturation. On physical examination, his heart rate is regular at 78/min, respirations are 25/min, and blood pressure is 135/85 mmHg. The hemoglobin concentration has remained

coughs up a large amount of mucoid sputum, n

atelectasis ac

A) Compression

B) Contraction

C) Resorption

A 58-year-old man with ischemic heart disease undergoes coronary artery bypass graft surgery under general anesthesia. Two days postoperatively, he experiences increasing respiratory difficulty with decreasing arterial oxygen saturation. On physical examination, his heart rate is regular at 78/min, respirations are 25/min, and blood pressure is 135/85 mmHg. The hemoglobin concentration has remained unchanged, at 13.7 g/dL, since surgery. After he coughs up a large amount of mucoid sputum, his condition improves. Which of the following types of atelectasis does he most likely have?

A) Compression

Resorption

B) Contraction



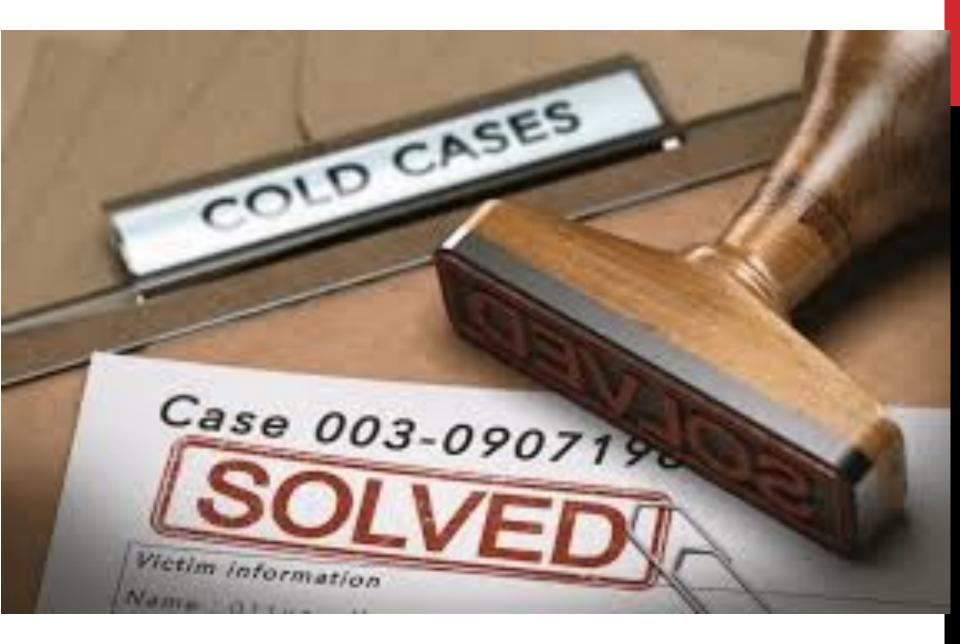

THANK YOU!