# ACUTE APPENDICITIS

### Appendicitis: an inflammation of the appendix

- one of the most common causes of the acute abdomen
- one of the most frequent indications for an emergent abdominal surgical procedure worldwide

## Anatomy -> part of the midgut and it's a true diverticulum

Iocated at the base of the cecum, near the ileocecal valve.

- The appendix is a true diverticulum of the cecum.
- **blood supply,** the appendiceal artery, is a terminal branch of the ileocolic artery

lead to increased visk af Diverticulum could be: complication pilse. true and contains all three layer of GIT Congenital

### Epidemiology

### most frequently in the second and third decades of life.

- The incidence is approximately 233/100,000 population and is highest in the 10-to-19-year-old age group
- male to female ratio of 1.4:1



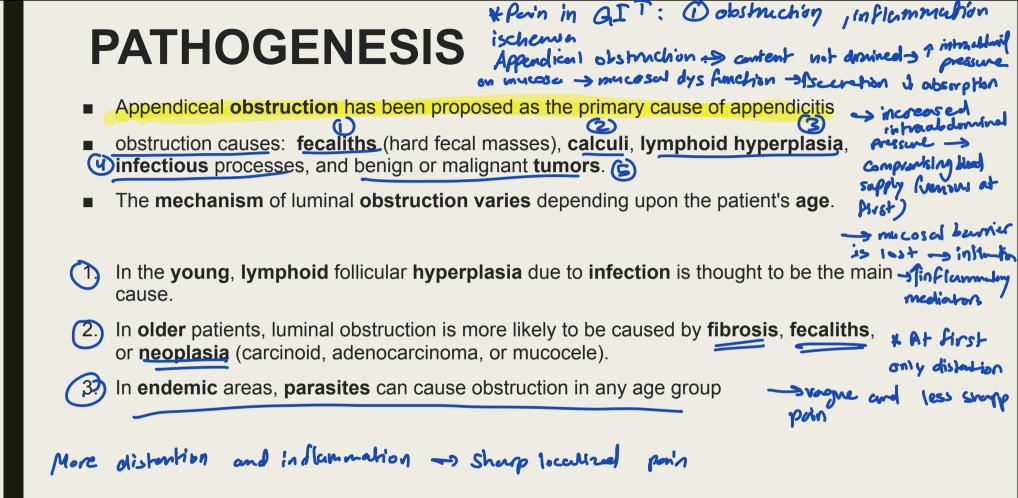

- The obstruction leads to an increase in luminal and intramural pressure, resulting in thrombosis and occlusion of the small vessels in the appendiceal wall, and stasis of lymphatic flow. As lymphatic and vascular compromise progresses, the wall of the appendix becomes ischemic and then necrotic.
- Bacterial overgrowth occurs within the diseased appendix. Aerobic organisms predominate early in the course, while mixed infection is more common in late appendicitis

- As the appendix becomes engorged, the visceral afferent nerve fibers entering the spinal cord at T8-T10 are stimulated, leading to vague central or periumbilical abdominal pain.
- Well-localized pain occurs later in the course when inflammation involves the adjacent parietal peritoneum.

## **CLINICAL FEATURES**

History

Classical symptoms:

Right lower quadrant (right anterior iliac fossa) abdominal pain

Anorexia

Nausea and vomiting

J-s due to sympathetic Stimulation

In the classic presentation, the patient describes the onset of abdominal pain as the first symptom. \_\_\_\_\_\_\_ it's a migratory pain from the performation area to the right iline bossa

periumbilical in nature with subsequent migration (50 to 60 % of patients).

Fever-related symptoms generally occur ater in the course of illness.

### Variation of symptoms

many patients, initial features are **atypical** or nonspecific and can include:

Indigestion

Flatulence

•Bowel irregularity

•Diarrhea

•Generalized malaise

The symptoms of appendicitis vary depending upon the **location** of the **tip** of the appendix,

anterior <u>most typical</u> retrocecal <u>vague</u> pelvic <u>can cause diarthen</u>

- no specific physical findings; feeling unwell with abdominal pain, low grade fever
- There are no physical findings, taken alone or in concert, that definitively confirmachy conditions a diagnosis of appendicitis. (sensitivity and specificity are variable)
- Commonly described physical signs include:
  - Rebound tenderness (also called blumberg sign) tenderness that occurs upon sudden release of pressure on the abdomen
  - McBurney's point tenderness is described as maximal tenderness at the 2/3 of the way from the umbilicus to the anterior superior iliac spine (ASIS)

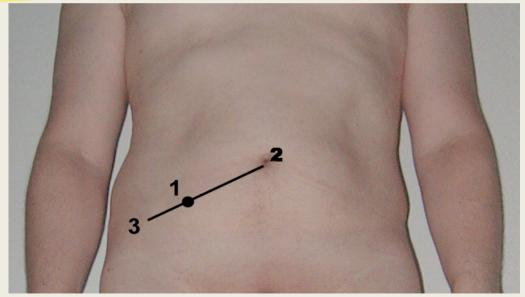

Rovsing's sign refers to pain in the right lower quadrant with palpation of the left lower quadrant.

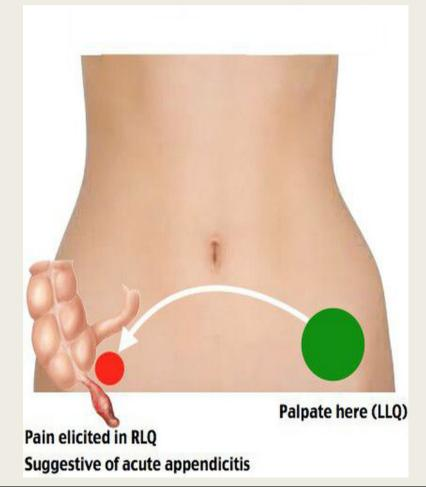

The **psoas** sign( retrocecal appendix). This is manifested by right lower quadrant pain with passive right hip extension. The inflamed appendix may lie against the right psoas muscle

### **FIGURE 1**

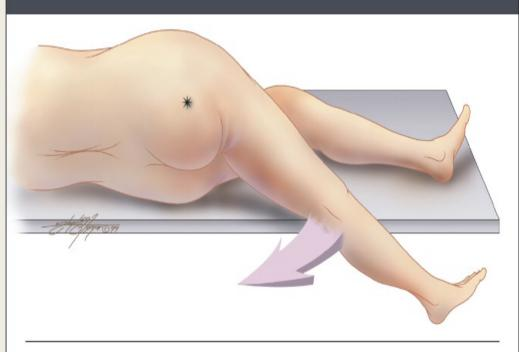

The psoas sign. Pain on passive extension of the right thigh. Patient lies on left side. Examiner extends patient's right thigh while applying counter resistance to the right hip (asterisk).

 The obturator sign is associated with a pelvic appendix. This test is based on the principle that the inflamed appendix may lie against the right obturator internus muscle. When the clinician flexes the patient's right hip and knee, followed by internal rotation of the right hip, this elicits right lower quadrant pain

-The sensitivity is low enough that experienced clinicians no longer perform this assessment.

Obturator internus

muscle

Appendix

With the patient in the supine position, the examiner passively flexes the right hip and knee. The leg is gently pulled laterally while maintaining position of the knee, causing internal rotation at the hip.

## Laboratory findings

- A mild leukocytosis (white blood cell count >10,000 cells/microL) is present in most patients with acute appendicitis + shift in the left for neutophils (bend cells.
- Approximately 80 percent of patients have a leukocytosis and a left shift
- Serum C-reactive protein (CRP)

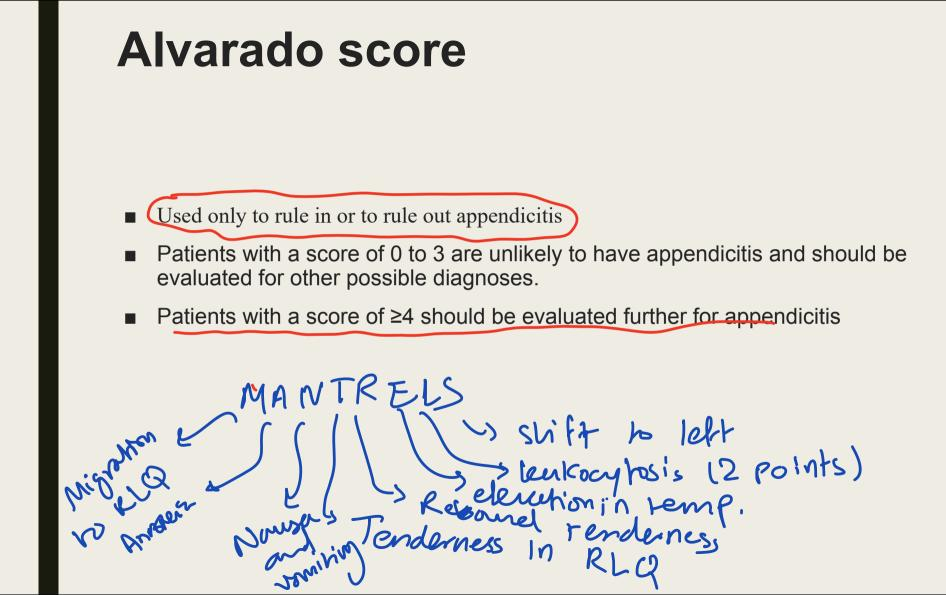

### **Alvarado score**

#### Algorithm: Diagnostic evaluation of suspected appendicitis

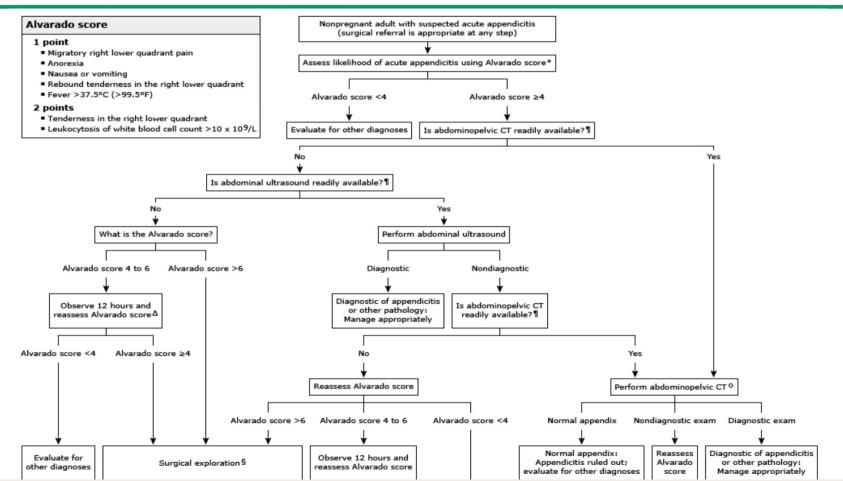

Tools

What is the Alvarado score? Perform abdominal ultrasound Alvarado score 4 to 6 Alvarado score >6 Diagnostic Nondiagnostic Diagnostic of appendicitis Observe 12 hours and Is abdominopelvic CT or other pathology: readily available? reassess Alvarado score∆ Manage appropriately Alvarado score <4 Alvarado score ≥4 Yes Reassess Alvarado score Perform abdominopelvic CT ♦ Alvarado score >6 Alvarado score 4 to 6 Alvarado score <4 Normal appendix Nondiagnostic exam Diagnostic exam Normal appendix: Reassess Diagnostic of appendicitis Observe 12 hours and Evaluate for Appendicitis ruled out; or other pathology: Surgical exploration § Alvarado other diagnoses reassess Alvarado score evaluate for other diagnoses Manage appropriately score Alvarado score ≥4 Alvarado score >6 Alvarado score 4 to 6 Alvarado score <4 Alvarado score <4 Evaluate for other diagnoses Observe 12 hours and reassess Alvarado score Alvarado score ≥4 Alvarado score <4 Laparoscopic evaluation with appendectomy (for women of reproductive age) Evaluate for other diagnoses OR appendectomy alone (for all men and women not of reproductive age)§

Tools

## **Imaging exam**

- Plain radiograph findings Plain radiographs are usually not helpful for establishing the diagnosis of appendicitis
- Ultrasound findings The most accurate ultrasound finding for acute appendicitis is an appendiceal diameter of >6 mm
- Computed tomography findings The following findings suggest acute appendicitis on standard abdominal computed tomography (CT) scanning with contrast including
- •Enlarged appendiceal diameter >6 mm with an occluded lumen
- Appendiceal wall thickening (>2 mm)
- •Periappendiceal fat stranding
- Appendiceal wall enhancement
- •Appendicolith (seen in approximately 25 percent of patients)

In a minority of patients, surgical exploration may be warranted if clinical suspicion for appendicitis is high but imaging studies are either negative, nondiagnostic, or unavailable. In such patients, appendicitis can only be diagnosed intraoperatively

## **DIFFERENTIAL DIAGNOSIS**

- Perforated appendix
- Cecal diverticulitis
- Acute ileitis
- Crohn's disease
- Tubo-ovarian abscess
- Pelvic inflammatory disease
- ✓■ Ruptured ovarian cyst
  - Ovarian and fallopian tube torsion
  - Ectopic pregnancy
  - **Renal colic**

### Management

© 2019 UpToDate, Inc. and/or its affiliates. All Rights Reserved.

#### Management of acute appendicitis in adults

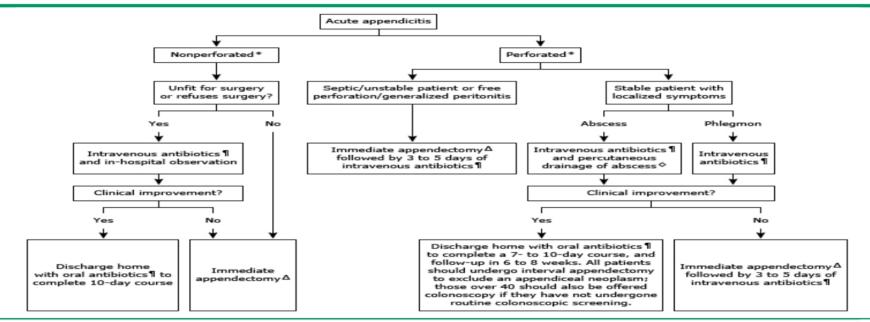

\* Perforated appendicitis, also referred to as complicated appendicitis, is characterized by a palpable mass in the right lower quadrant on physical examination or by a phlegmon (inflammatory mass) or abscess on imaging studies. Nonperforated appendicitis, also referred to as simple or uncomplicated appendicitis, does not have any clinical or radiologic signs of perforation.

¶ The choice of antibiotics varies by clinical situations and is constantly evolving. Refer to related topics in UpToDate for information on antibiotic selection.

 $\Delta$  Immediate appendectomy, as opposed to interval appendectomy, should be performed within 12 hours of decision to operate, except in the case of unstable/septic patient or the presence of free perforation or generalized perforation, where surgery should be performed emergently.

Immediate appendectomy is an alternative option for patients with an appendiceal abscess, especially if the abscess is not amenable to percutaneous drainage.

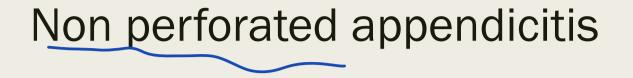

- for acute nonperforated appendicitis in a stable patient
- 1. appendectomy within 12 hours
- 2. Hydration
- 3. pain control
- 4. intravenous **antibiotics** while awaiting surgery.

### **PERFORATED APPENDICITIS**

### Unstable patients or patients with free perforation

 For patients who are septic or unstable, and for those who have a free perforation of the appendix or generalized peritonitis, emergency appendectomy is required, as well as drainage and irrigation of the peritoneal cavity. Emergency appendectomy in this setting can be accomplished open or laparoscopically; the choice is determined by surgeon preference with consideration of patient condition and local resource

## **PERFORATED APPENDICITIS**

- Stable patients : immediate appendectomy or initial nonoperative management. Both approaches are safe.
- Patients with an appendiceal abscess should be treated with intravenous antibiotics and percutaneous, image-guided drainage of the abscess. Immediate appendectomy is an alternative option for these patients, especially if the abscess is not amenable to percutaneous drainage
- Patients with a phlegmon of the right lower quadrant should be treated with intravenous antibiotics. Repeat imaging is often performed to follow the resolution (or progression) of the phlegmon, and to exclude other complications that could evolve over time (eg, abscess formation).
- Patients who fail initial antibiotic therapy clinically or radiographically require rescue appendectomy, whereas those who respond to initial antibiotic therapy can be discharged with oral antibiotics to complete a 7- to 10-day course (in total) and return for follow-up in six to eight weeks.

### Medical Management

>state patient not perforated give IV antibioties > Disaduantage: recurrence and hospital stay