RAED AL-TAHER, M.D.

# Pediatric Solid Tumors

# The International Classification of Childhood Cancer, Third Edition (ICCC-3)\*

- Leukemias, myeloproliferative diseases, and myelodysplastic diseases
- II. Lymphomas and reticuloendothelial neoplasms
- III. CNS and miscellaneous intracranial and intraspinal neoplasms
- nervous cell tumors (sold humors)
- v. Retinoblastoma (sold homors)

- VI. Renal tumors (solid humors)
- VII. Hepatic tumors (Solid wmorr)
- VIII. Malignant bone tumors
- IX. Soft tissue and other extraosseous sarcomas
- X. Germ cell tumors, trophoblastic tumors, and neoplasms of gonads
- xı. Other malignant epithelial neoplasms and malignant melanomas
- XII. Other and unspecified malignant neoplasms

<sup>\*</sup> E. Steliarov a-Foucher, C. Stiller, B. Lacour, and P. Kaatsch, "International Classification of Childhood Cancer, third edition," Cancer, vol. 103, no. 7, pp. 1457–1467, 2005.

Mysterious embryonal tumor | Arising from neuroblasts | Unpredictable behavior

outcome between different children and eithout any Bridence.

primordial cells that form neurons

proliterate abnormally

- > 5-10% of all childhood cancers (most common introblomin)
  ancer of childhos
- ► Age of onset
  - Infancy ~30% sbetter prymosis
  - 1-4 years ~50%
  - 10–14 years ~5%
- ► M> F (slight)

- ► Sites of Origin
- \* Adrenal medulla (~50%)
- Abdominal sympathetic ganglia (~25%)
  Posterior mediastinum (~20%)
- Pelvis (~3%)

  Neck (~3%)

Primary sites for neuroblastoma

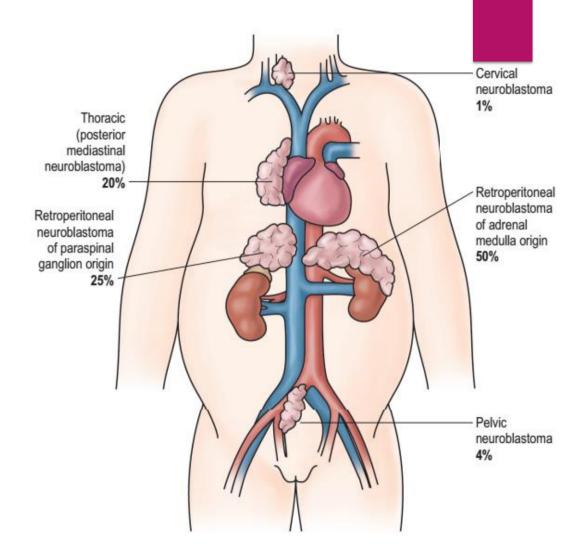

- ▶ Pathology
  - Tumor appears as soft with areas of hemorrhage and necrosis.

More mature areas tend to be firm.

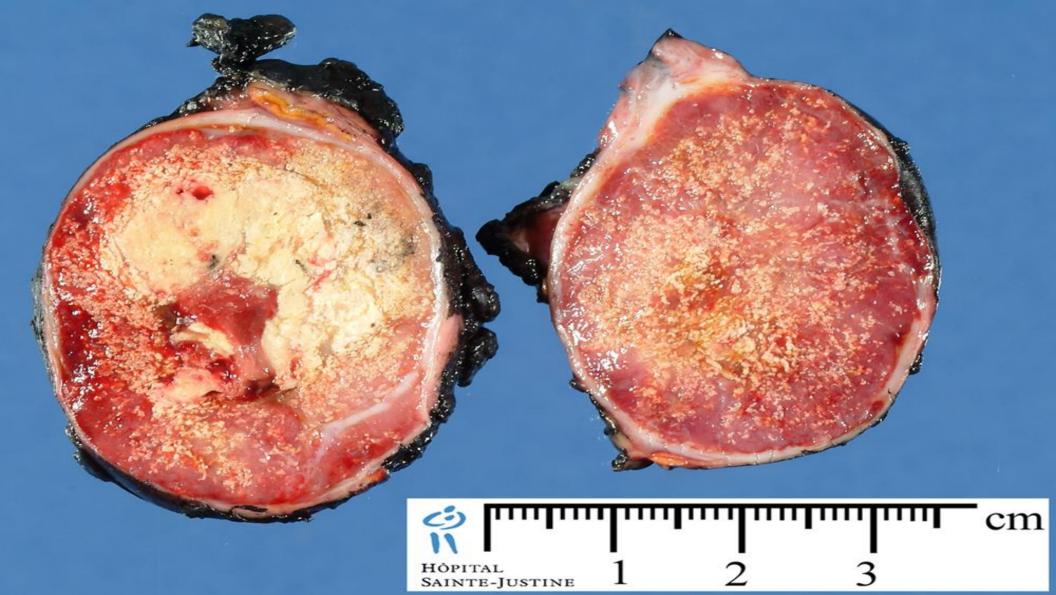

- ▶ Pathology
  - Histological appearance is as sheets of dark blue round cells with scanty cytoplasm, embedded in a delicate vascular stroma.

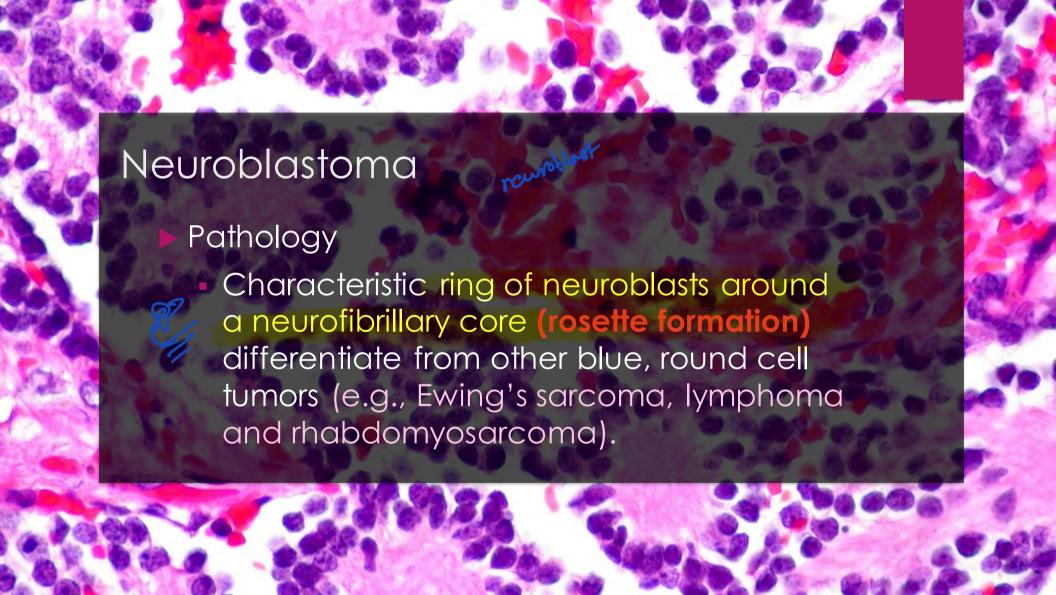

### \* Richer Stoma - stætter prognosis

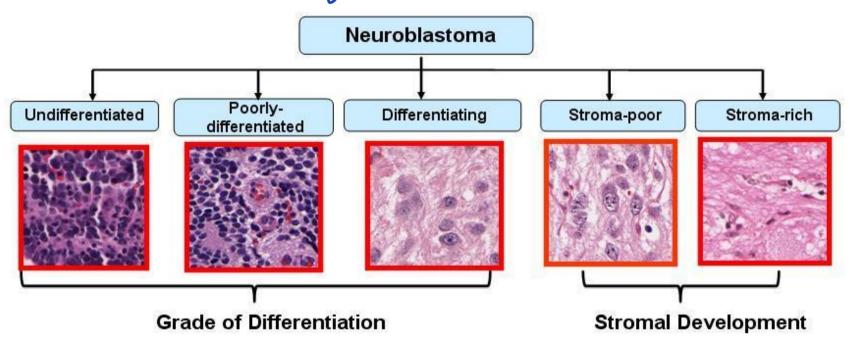

- ▶ Pathology
  - Tends to spread with local extension and encasement of major vessels.
- May metastasize to lymph nodes, bones, bone marrow, liver and skin.
  - Secondary spread is usually associated with large primaries (except stage 4S tumors).

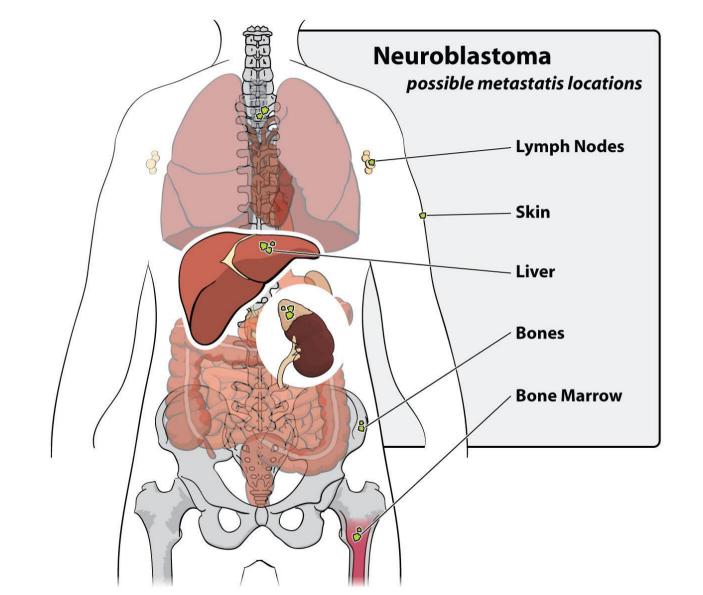

- Shimada System Classification 

  Shimada System Classification
  - Based on the
    - 1. Mitosis karyorrhexis index (MKI) & Fundable
    - 2. Age of child -> in front: better prognoss
    - 3. Degree of differentiation (towards ganglioneuroma)
    - 4. Stroma-rich or stroma-poor

- ► Shimada System Classification
  - Favorable prognosis:

infants | low MKI | stroma-rich | well differentiated or intermixed differentiation

## The International NB Pathology Classification (the Shimada System)

International Neuroblastoma Pathology Classification		Prognostic Group
NEUROBLASTOMA	SCHWANNIAN STROMA POOR	
<1.5 years	Poorly differentiated or differentiating, and low or intermediate MKI tumor	Favorable
1.5–5 years	Differentiating and low MKI tumor	
<1.5 years	(a) Undifferentiated tumor or (b) high MKI tumor	Unfavorable
1.5–5 years	(a) Undifferentiated or poorly differentiated tumor, or (b) intermediate or high MKI tumor	
≥5 years	All tumors	
Ganglioneuroblastoma, intermixed	Schwannian stroma rich	Favorable
Ganglioneuroblastoma, nodular	Composite schwannian stroma rich/stroma-dominant and stroma poor	Unfavorable or favorable (based on nodule histology)
Ganglioneuroma	Schwannian stroma-dominant	Favorable
Maturing		
Mature		

- ► Cytogenetics and Prognostic Factors
  - MYCN gene amplification (poor prognosis)
  - J- DNA ploidy (poor prognosis)
  - Multidrug resistance-associated protein (MRP) (poor prognosis)
    - Ch 17q gain, Ch 1p deletion
  - Expression of the H-ras oncogene (low-stage disease)
  - CD44 expression (good prognosis)
  - TRKA expression (good prognosis)

- ► Clinical Features
  - Palpable abdominal mass
  - Children often appear sick, lethargic with fatigue
  - Bone pain (mets to the bone or bone marrow)
  - · Weight loss (high energy expanditure of the muss)
  - Fever, sweating and anemia

- ► Unusual But Characteristic Features
  - Periorbital ecchymosis or proptosis (racoon eyes) retro-orbital secondaries
  - Horner's syndrome<sup>1</sup> apical thoracic tumors
  - Progressive cerebellar ataxia and trunk opsomyoclonus
  - Dancing eye syndrome
  - Progressive paraplegia extradural cord compression
  - Hypertension (~25%) catecholamine production or renal artery compression
  - Skin nodules stage 4S disease
    - Diarrhea (VIP) release

 Proptosis SVC syndrome-Characteristic -Hypertension med's rebusing maplestic maplestic med on the state of th Features Abdominal fullness. discomfort, and occasionally obstruction & Sometimes neuroblastona will be active releasing whetholomines so these children ould be hipertensive

#### \*No specfic labs:

- ► Investigations
  - ↑↑ VanillyImandelic acid (VMA) and homovanillic acid (HVA) in urine urinary metabolites of catecholamines

In which child sill be normal

- ↑ ferritin
- † lactate dehydrogenase (LDH)
- ↑ Neuron specific enolase (NSE)

- Investigations
  - AXR tumor calcification (~50%)
  - US solid vs. cystic | renal vein and caval involvement
  - CT/MRI scans anatomy of tumor | metastases | intraspinal extension ("dumb-bell" tumor)
  - Radio-isotopes MIBG1 scan or nuclear scan

- ►Investigations
  - Biopsy percutaneous or open > confirm diagnosis
  - Bone marrow

- International Neuroblastoma Staging System (INSS)
  - -Stage 1 completely resectable localized tumor
  - Stage 2 incompletely resected tumor and/or presence of +ve I/L nodes
  - Stage 3 primary tumor crossing the midline | unilateral tumor with +ve C/L nodes | midline tumor with bilateral +ve nodes
  - Stage 4 tumor with spread to other organs, bone or lymph nodes
    - >Stage 4\$ infants) skin, liver and bone marrow

I/L: ipsilateral C/L: contralateral

#### International neuroblastoma staging system (INSS) 1989

Stage 1	Localized tumor with complete gross excision, ±microscopic residual disease; representative I/L nodes –ve for tumor microscopically (nodes attached to and removed with the primary tumor may be +ve)
Stage 2A	Localized tumor with incomplete gross excision; representative I/L no adherent lymph nodes negative for tumor microscopically
Stage 2B	Localized tumor±complete gross excision, with I/L nonadherent lymph nodes +ve for tumor. Enlarged contralateral lymph nodes must be negative microscopically
Stage 3	Unresectable unilateral tumor infiltrating across the midline, ±regional node involvement; or localized unilateral tumor with C/L regional node involvement; or midline tumor with bilateral extension by infiltration (unresectable) or by node involvement
Stage 4	Any primary tumor with dissemination to distant lymph nodes, bone, bone marrow, liver, skin, and/or other organs (except as defined for stage 4S)
Stage 4S	Localized primary tumor (as defined for stage 1, 2A, or 2B), with dissemination limited to skin, liver, and/or bone marrow (limited to infants <1 year). Marrow involvement should be minimal (i.e., <10% of total nucleated cells identified as malignant by bone biopsy or by bone marrow aspirate). More extensive bone marrow involvement would be considered to be stage IV disease. The results of the MIBG scan (if performed) should be –ve for disease in the bone marrow

#### ► Stage 4S Neuroblastoma

- ~30% of infantile neuroblastoma
- Spontaneous regression is possible
- > 80% → survive without any specific treatment

Features:

Hepatosplenomegaly (may cause respiratory failure | can be treated with low dose radiotherapy or cyclophosphamide)

Subcutaneous nodules ('Blueberry muttin' spot)

Positive bone marrow pair

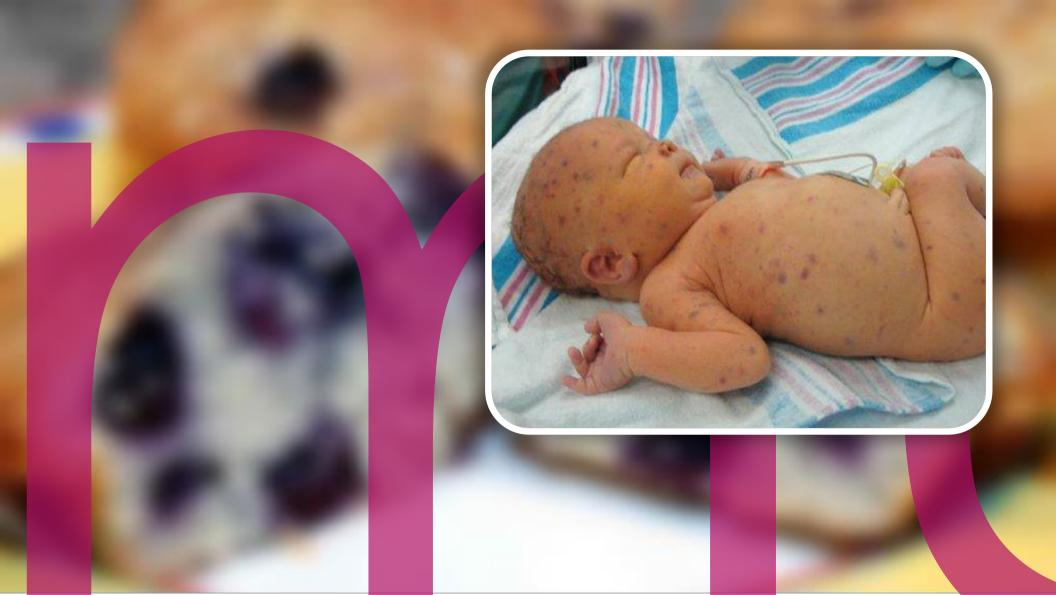

- ▶The International Neuroblastoma Risk Group (INRG)
  - It defines risk group by:
    - ✓ pretreatment grade
    - ✓ postsurgery INSS staging
    - ✓ GGE (Infants → better prognosis for all stages → e.g. 5YSR in stage 4 is ~75%).
    - ✓ tumor biology, histology and MYCN status

### **Risk Groups**

Patients are assigned into one of three groups (Predicted 3 year survival ra	ates)
Low risk >90%	
Intermediate risk 70–90%	
High risk <30%	

- Management
  - Tumor biopsy (to assess MYCN status → direct Mx plan)

- Surgical resection alone
  - ✓ low risk group: stage 1 | stage 2 (<1 yr old) | stage 4\$
  - ✓ absence of IDRF preresection

- ► Management
  - Neoadjuvant chemotherapy → Surgery
    - +/- radiotherapy (for residuals)
      - ✓ Intermediate risk group
      - ✓ Intraspinal extension | apical thoracic tumors

- ► Management
  - Neoadjuvant chemotherapy → Surgery → Adjuvant chemotherapy +/- radiotherapy
    - ✓ High risk group

- Surgery
  - Aim of surgery: to achieve complete resection.
  - Aim of surgery: to achieve complete resection
     Aim of second-look procedure: to achieve as complete a debulking as possible

 Possible role for laparoscopic and thoracoscopic surgery: diagnostic, biopsy taking, +/- excision of smaller tumors

- New Treatments
  - I<sup>131</sup> labeled MIBG
  - New chemotherapy agents
  - Immunologic therapy (monoclonal antibodies, cytokine therapies and vaccines)
  - Antiangiogenic factors
  - Other experimental agents (tyrosine kinase inhibitors, direct targeting of MYCN amplified cells)

## Nephroblastoma Wilms' Tumor

Highly malignant renal tumor | Derived from embryonic tissue |

Reasonable prognosis due to successful multimodal therapy

#### Wilms' Tumor

▶The most common pediatric renal tumor

►The second most common intra-abdominal malignancy (after neuroblastoma)

▶~10% of all pediatric malignancies

- ► Median age of onset: 3.5 years
- y Different than neurobastical

  sif diagnosed later

  10 life: Letter prognosis
- ightharpoonup M:Fratio = 0.9:1 (unilateral) | 0.6:1 (bilateral)

- Solitary 88% | multicentric 12% of the same
- ► Unilateral 93% | bilateral 7% (synchronous 85% | metachronous 15%)

- Sporadic (>90%)
  - Association with congenital anomalies (~5% | GU anomalies)
  - Familial/hereditary (1–2% | multiple | bilateral | earlier age of onset)
  - Syndromic (<1% | Overgrowth phenotypic syndromes (as BWS) | Nonovergrowth phenotypic syndromes (as WAGR & Denys–Drash syndrome))

- ▶ Pathology
  - Arises from fetal undifferentiated metanephric blastema tissue

- Favorable histology (90%)
   tubular epithelial, blastemal, and stromal elements
- Unfavorable histology (10%)

anaplasia (focal or diffuse nuclear enlargement)

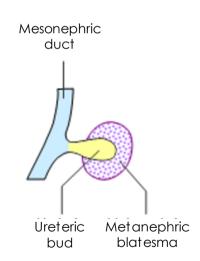

- ► Clinical Features
  - Usual presentation is a small child with:

    - √abdominal pain (~20%)
    - ← hematuria (~20%)

- Clinical Features
  - Rarer features include:
    - **✓**UTI
    - √ Fever (from tumor necrosis)
    - Varicocele remestion per per per (restrented reins)
    - Acute abdomen with tumor hemorrhage or rupture

- Investigations (non specific)
  - βFGF
  - Renin
  - Erythropoietin
  - Cytogenetics studies

- ► Investigations
- \* no chilication unlike neuroblastoma

- US
- CT Scan/MRI staging, extension into renal veins and cava (~40%) schunclerestic
- Bone and brain scan to identify mets
- Echocardiogram right atrial involvement
- Arteriography preoperative embolization in large tumors, solitary kidney, bilateral tumors, or tumor in a horseshoe kidney
- DMSA bilateral WT to assess individual renal function

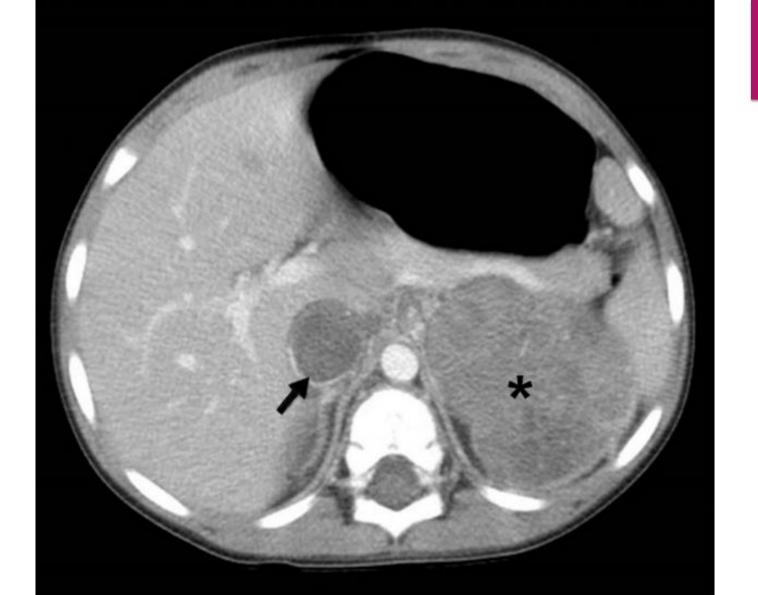



#### Staging of WT

WT has been divided into five stages (with some national differences)

Stage I – confined to kidney and completely excised

Stage II – extending beyond kidney but completely resected

Stage III – incompletely resected, +ve abdominal lymph nodes, peritoneal spread, rupture (pre or intraoperative), open biopsy

Stage IV – distant metastasis (lungs, liver, bone, or brain)

Stage V – bilateral synchronous

- ► Histological Risk Stratification
  - LOW-risk: Mesoblastic nephromas | cystic partially differentiated WT | completely necrotic WT
  - Intermediate-risk: Nephroblastoma (epithelial, stromal, mixed type) | regressive type (>2/3 necrotic) | focal anaplasia
  - High-risk: Nephroblastoma (blastemal type and diffuse anaplasia)

- ► Management options:
  - Neoadjuvant chemotherapy → Surgery
    - ✓ downstage the tumor
    - √ ↓ operative morbidity

Surgery → adjuvant chemotherapy

- Surgery
  - Nephrectomy including perinephric fascia and regional lymph nodes
  - Partial Nephrectomy:
    - ✓ Bilateral WT
    - Contralateral pre-existing abnormality of kidney
    - ✓ WT in single kidney

  - Hepatic or pulmonary metastatectomies

- ▶ Prognosis
  - Stage I-III: SR >90%
  - Stage IV : SR ~70%
  - Most important prognostic factors:
    - √ Stage (low vs high)
    - ✓ Tumor histology (favorable vs unfavorable)
    - ✓ Age at diagnosis (↓ survival in infants)
    - ✓ Recurrence

# elearning.ju.edu.jo

TO DOWNLOAD